

## Histopathologic Alterations Associated with the Transplanted Homologous Dog Liver<sup>1</sup>

DONALD R. BROCK<sup>2</sup> AND THOMAS E. STARZL<sup>3</sup>

*Departments of Pathology and Surgery, Northwestern University Medical School,  
Chicago 11, Illinois*

*Received January 8, 1962*

### INTRODUCTION

The technical problems and clinical course after transplantation of the homologous dog liver have been recently described (Moore *et al.*, 1960; Starzl *et al.*, 1960, 1961). The rejection pattern was similar to that seen with other vascularized homografts. Survival averaged six to ten days but was as long as twenty and a half days (Starzl *et al.*, 1961). The present study characterizes the histopathologic changes in 80 animals in which homotransplantation of the liver was performed.

After homografting of various organs, pathologic changes have not been generally demonstrable in the host organs. Simonsen *et al.* (1953) found no consistent alterations in the spleen, liver, heart or adrenal glands after renal homotransplantation. In a study of liver homografts, Moore (Moore *et al.*, 1960) did not mention a systemic response. In the present study, a marked systemic response in a variety of host organs will be described which, it is thought, was indicative of total reticuloendothelial participation in the rejection of the liver homograft.

### METHODS

The technique of liver transplantation was previously described (Starzl *et al.*, 1960). The graft was placed within the liver fossa after removal of the recipient dog's liver. Splenectomy was performed.

Autopsies were performed on all animals and the specimens were fixed in formalin. Hematoxylin and eosin stains were used routinely. Periodic acid-Schiff, Masson, iron reticulum and oil red O or Sudan black B stains were also employed to aid in interpreting the sequence of events in parenchymal and mesenchymal tissues but data from these stains will not be presented at this time since they would appear to warrant a separate report.

### RESULTS

#### ALTERATIONS RELATED TO SURGICAL ARTEFACTS OF THE TRANSPLANTATION PROCEDURE

Well-defined outflow block (Fig. 1), patterned by constant hepatic vein and variable distal (central) venous congestion with marked perivenous lymphatic

<sup>1</sup> Aided by Grant A-3176 from the United States Public Health Service, National Institutes of Health, Bethesda, Maryland.

<sup>2</sup> Present address: St. Mary Hospital, 36475 West Five Mile Road, Livonia, Michigan.

<sup>3</sup> Markle Scholar. Present address: University of Colorado School of Medicine, Denver, Colorado.

dilatation commonly characterized the livers of those animals surviving 48 hours or less. Focal areas of central vein endothelial necrosis and obstruction occurred. Residual evidence of outflow block was sometimes present in long-term survivors. Such changes are known to be due to hepatic ischemia rather than a specific effect of homotransplantation (Starzl *et al.*, 1960).

Two specific control procedures were carried out. In the first, cholecystojejunostomy with entero-enterostomy was performed after ligation of the common duct in four dogs, since this was the means of provision for internal biliary drainage in the transplants. The dogs were sacrificed at 5, 13, 14, and 15 days. Liver function studies were uniformly normal. Histologic studies of the liver were either normal or revealed a minimal periportal polymorphonuclear leukocytic infiltrate always with an undisturbed hepatic architecture. All other organs were histologically normal.

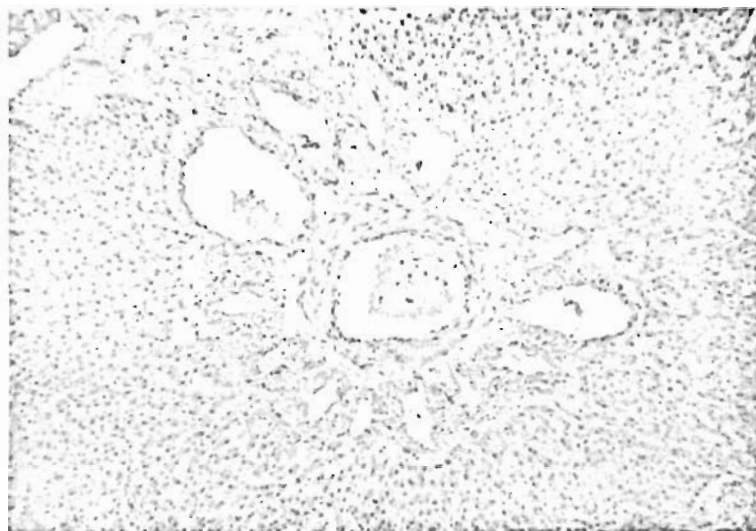

FIG. 1. Liver from dog surviving 10 hours. Note portal venous and lymphatic engorgement characteristic of outflow block,  $\times 43$ .

In the second, four dogs had autografts of the liver, employing the same technique as with homografts. These animals were sacrificed after 7 to 15 days. Liver architecture was completely preserved with no evidence of infiltrate. Focal myocardial infarcts were present, but there were no other changes in host organs.

#### ALTERATIONS NOT RELATED TO SURGICAL ARTEFACTS OF THE TRANSPLANTATION PROCEDURE

##### *The liver*

Generalized Kupfer cell enlargement with increased nuclear basophilism was noted at 10 hours (Fig. 2). This change was constant throughout all subsequent survival intervals. Focal Kupfer cell proliferation did not occur. Endothelial activation was present in all sized vessels as evidenced by increased nuclear basophilism and increased size of the endothelial cells at 18 hours. Endothelial and adventitial proliferation was seen regularly after 5 days. Occasionally, arteriolar hyalin degeneration was manifest at this time (Fig. 3).

Mononuclear cell at scantily present at 4 d were ovoid or irregularly shaped with eccentric deeply basophilic cytoplasm. The aggregating elongated cells in tion, similar isolated ce



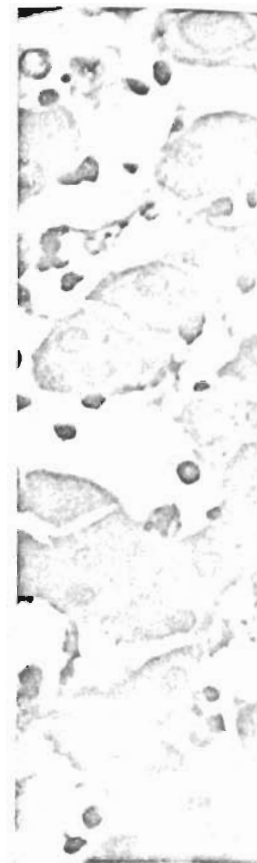

FIG. 2. Liver from

Parenchymal architecture shortly after surgery. Shortly after of hepatic cell loss 4 days, undisturbed architecture after 5 days cases was virtually behaved in a similar manner.

Despite very extensive reticular matrix to be

Mononuclear cell aggregates which were absent during the first 48 hours and scantily present at 4 days were very numerous after 5 days (Fig. 4). These cells were ovoid or irregularly shaped and resembled plasmacytes. They possessed an eccentric deeply basophilic ovoid nucleus and variable amounts of light basophilic cytoplasm. The aggregates were commonly intimately associated with fixed proliferating elongated cells in perivascular areas or portal tract supportive tissue. In addition, similar isolated cells were present diffusely within the hepatic parenchyma.

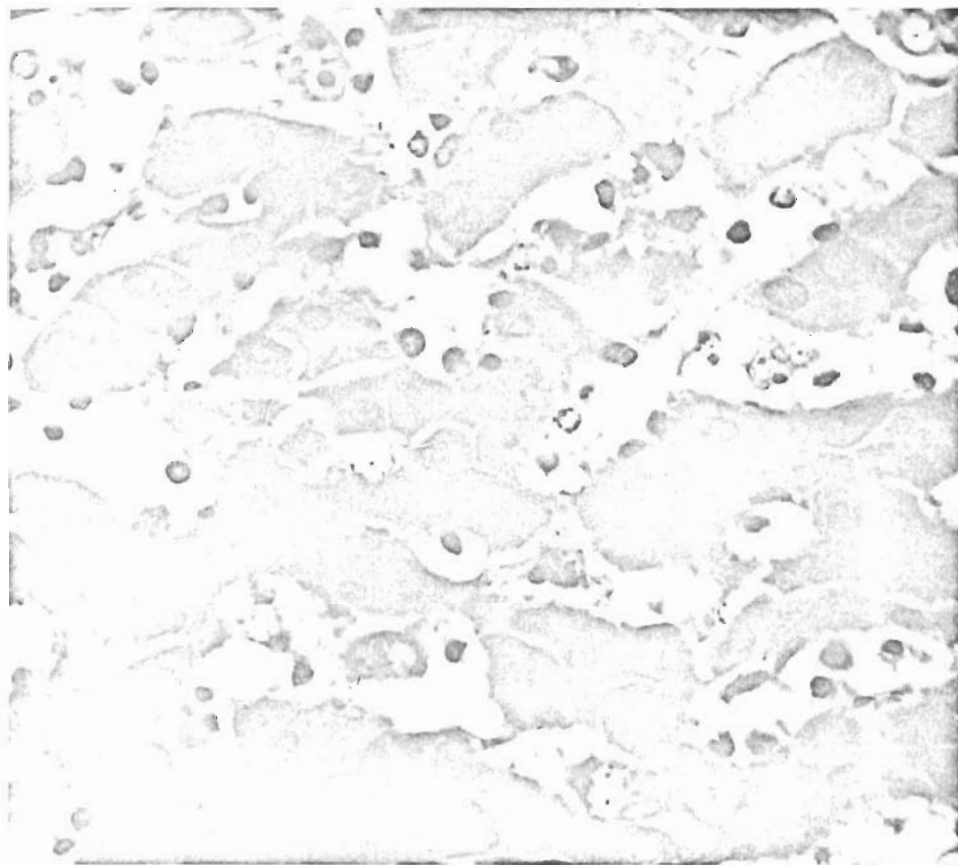

FIG. 2. Liver from dog surviving 10 hours illustrating Kupfer cell activation,  $\times 263$ .

Parenchymal architecture was well-preserved during the first 4 or 5 days after surgery. Shortly after the above-described mononuclear infiltration, varying degrees of hepatic cell loss developed most prominently around the central vein. After 6 days, undisturbed architecture was noted in only one dog. The degree of parenchymal loss after 5 days was crudely related to the period of survival and in several cases was virtually complete (Figs. 5a and b). Intrahepatic ductal epithelium behaved in a similar manner, being extensively sloughed after the fifth day.

Despite very extensive parenchymal destruction, reticulum stains revealed the reticular matrix to be intact. Fatty alterations presented no consistent pattern.

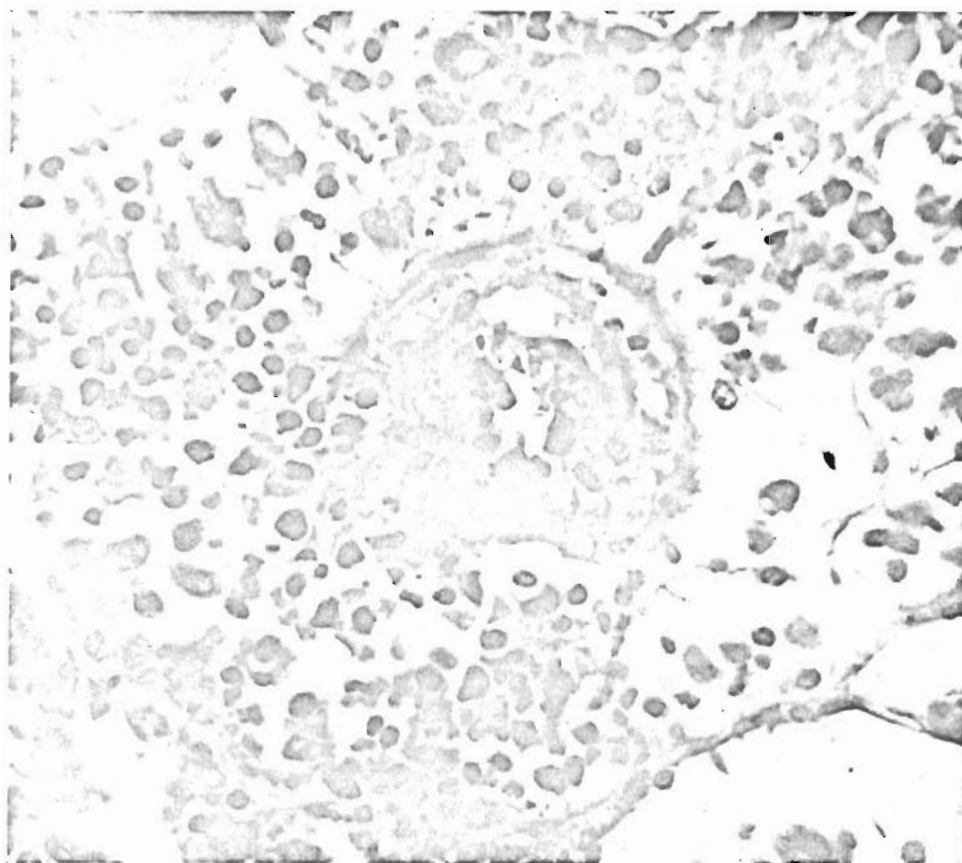

FIG. 3. Arteriole of liver showing endothelial and perithelial proliferation with focal hyaline degeneration,  $\times 263$ .

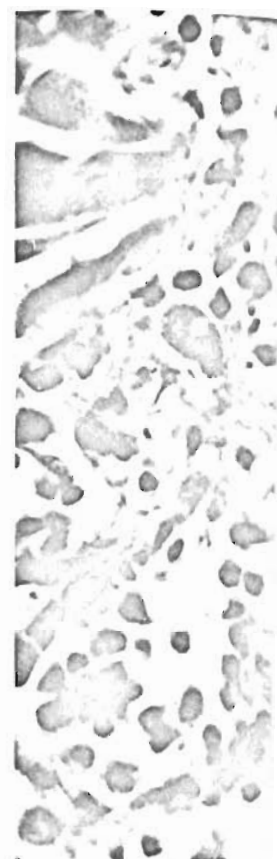

FIG. 4. Liver: 10 day post-plasmacytic.

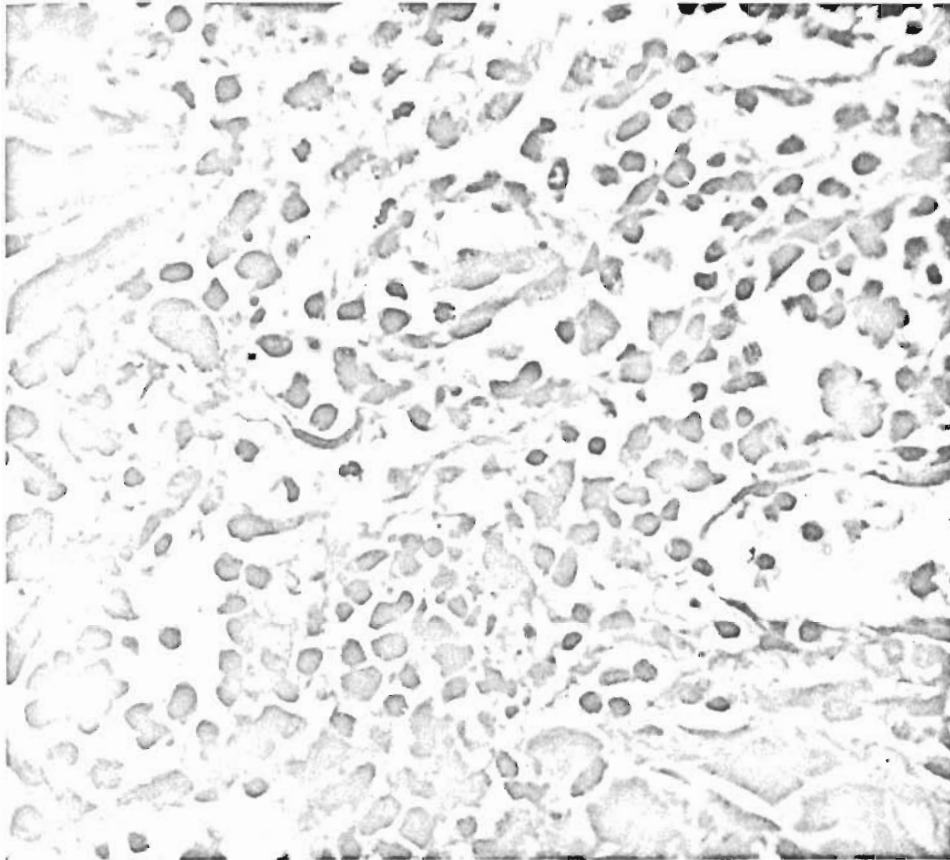

FIG. 4. Liver: 10 day survival,  $\times 263$ . Periportal and parenchymal infiltrate is primarily plasmacytic.

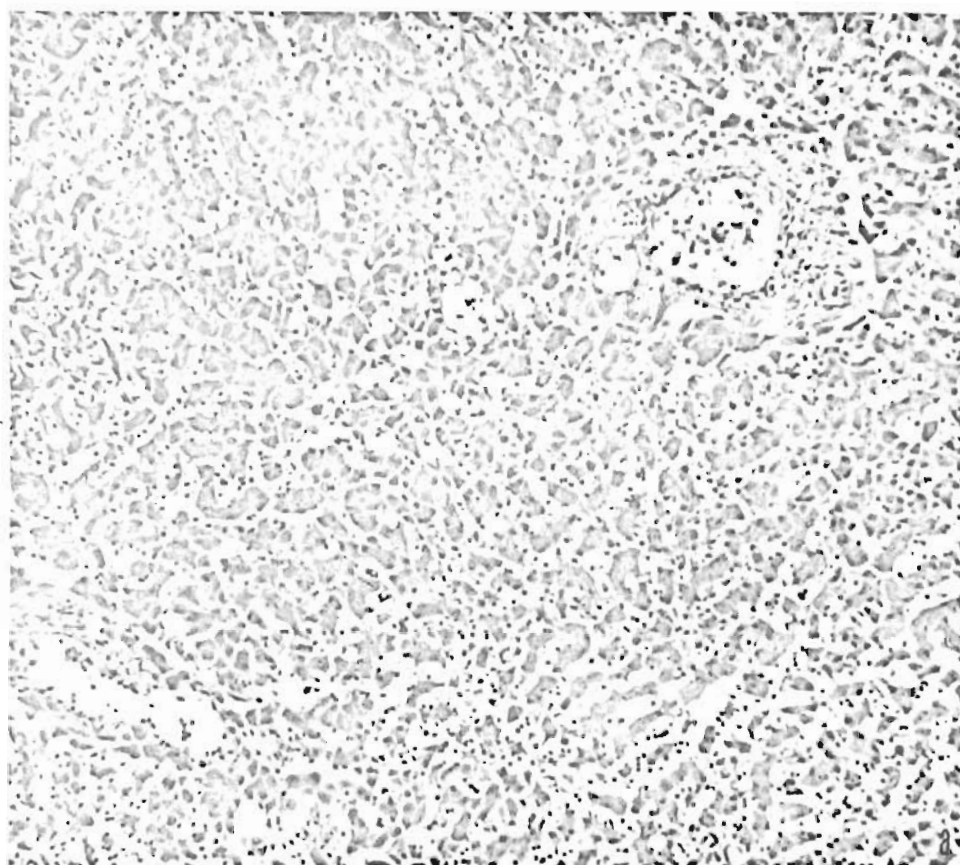

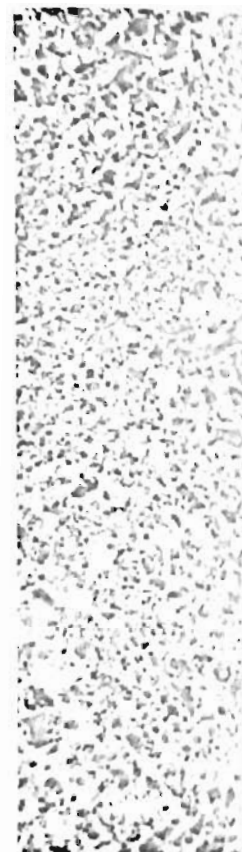

FIG. 5. General hepatic architecture: (a) 9 day survival,  $\times 42$ ; (b) another dog, 8 day survival,  $\times 42$ .

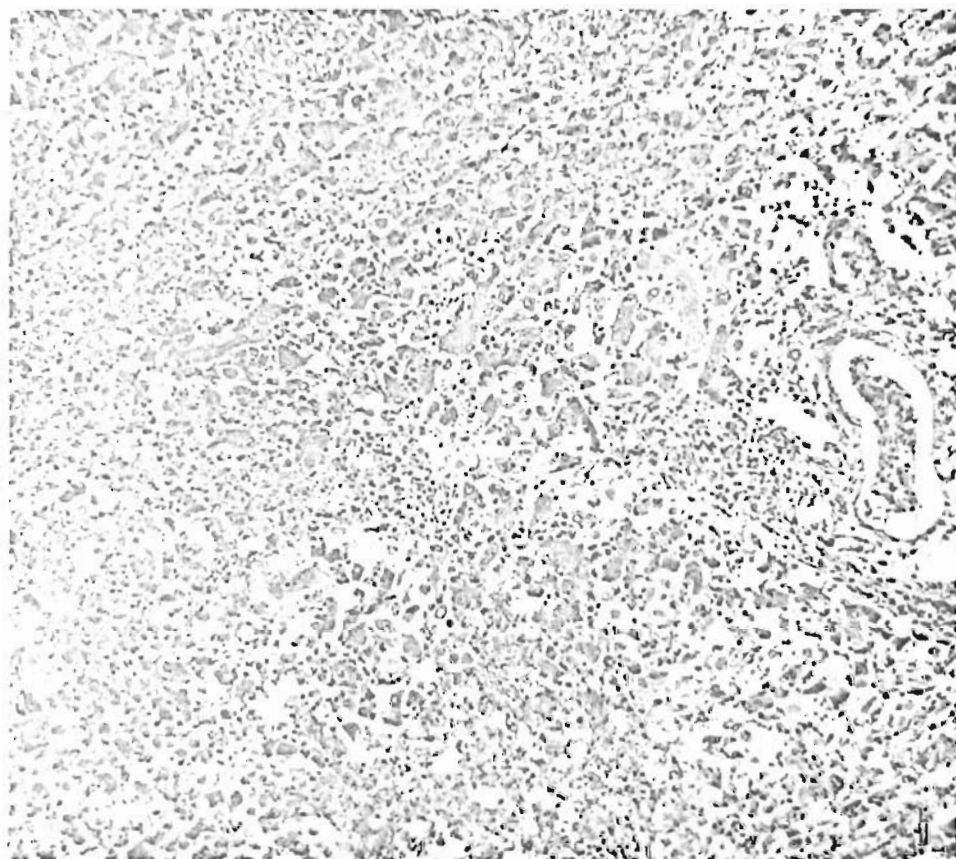

FIG. 5b.





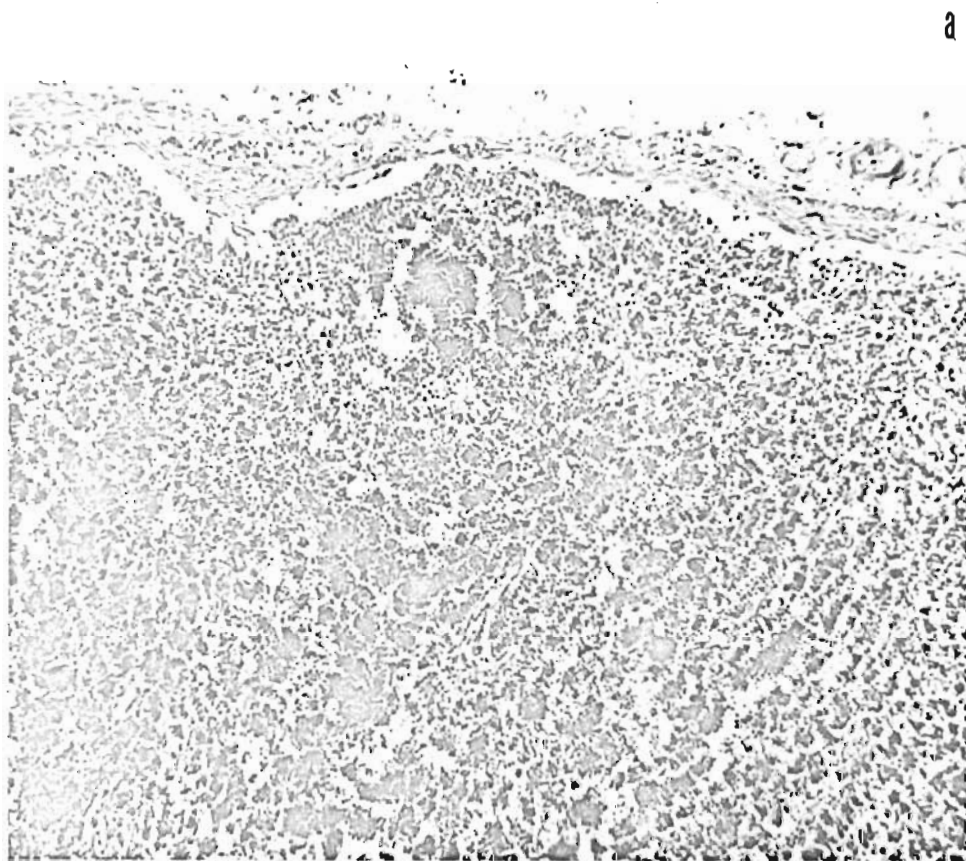

a

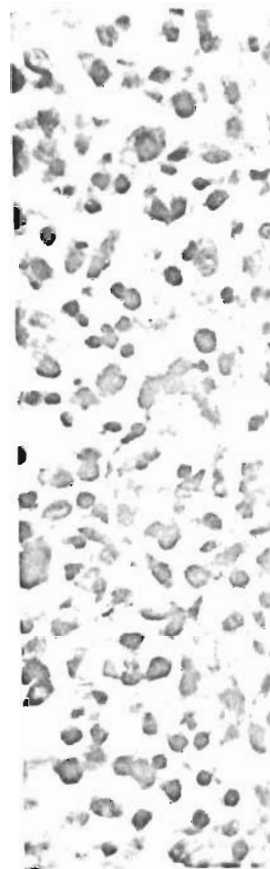

FIG. 6. Lymph node from dog surviving 20 days: (a) cortical depletion,  $\times 82$ ; (b) cortical cell type primarily mononuclear and plasmacytic,  $\times 232$ .



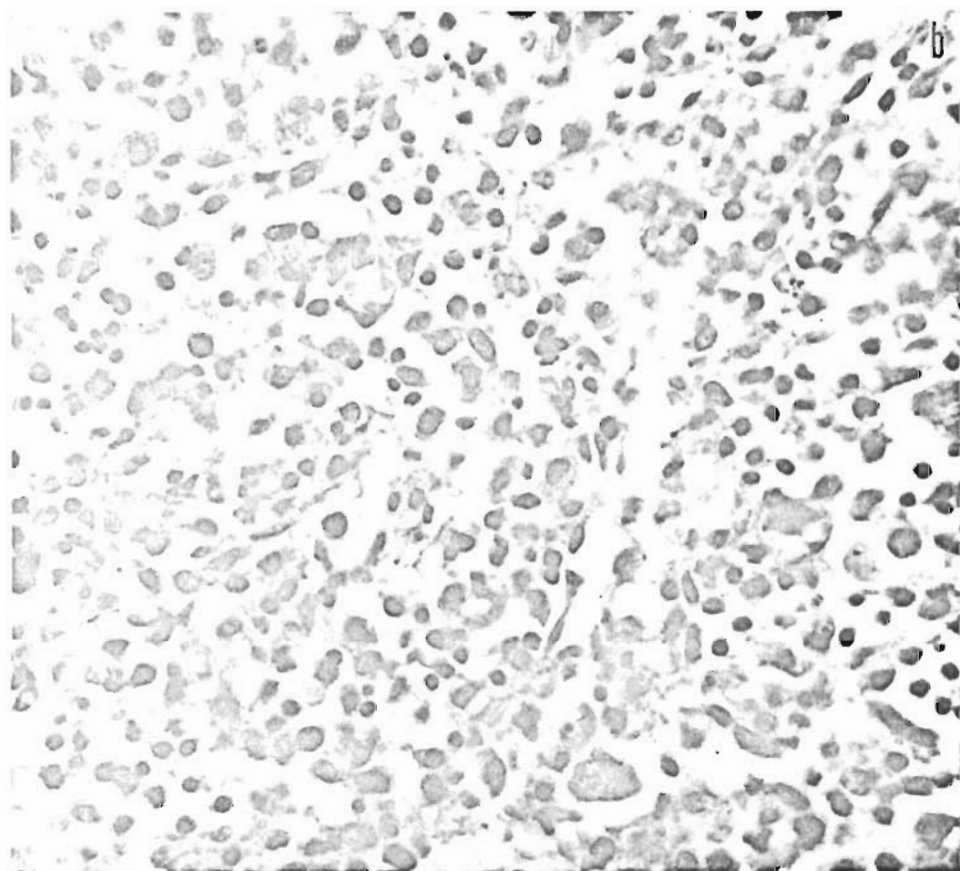

FIG. 6b.

### Recipient tissues

**Lymph nodes:** Progressive changes occurred in the enlarged mediastinal, cervical and mesenteric lymph nodes. As early as the fifth day definite cortical thinning was present with decreased numbers of follicles. The follicles were discrete and composed

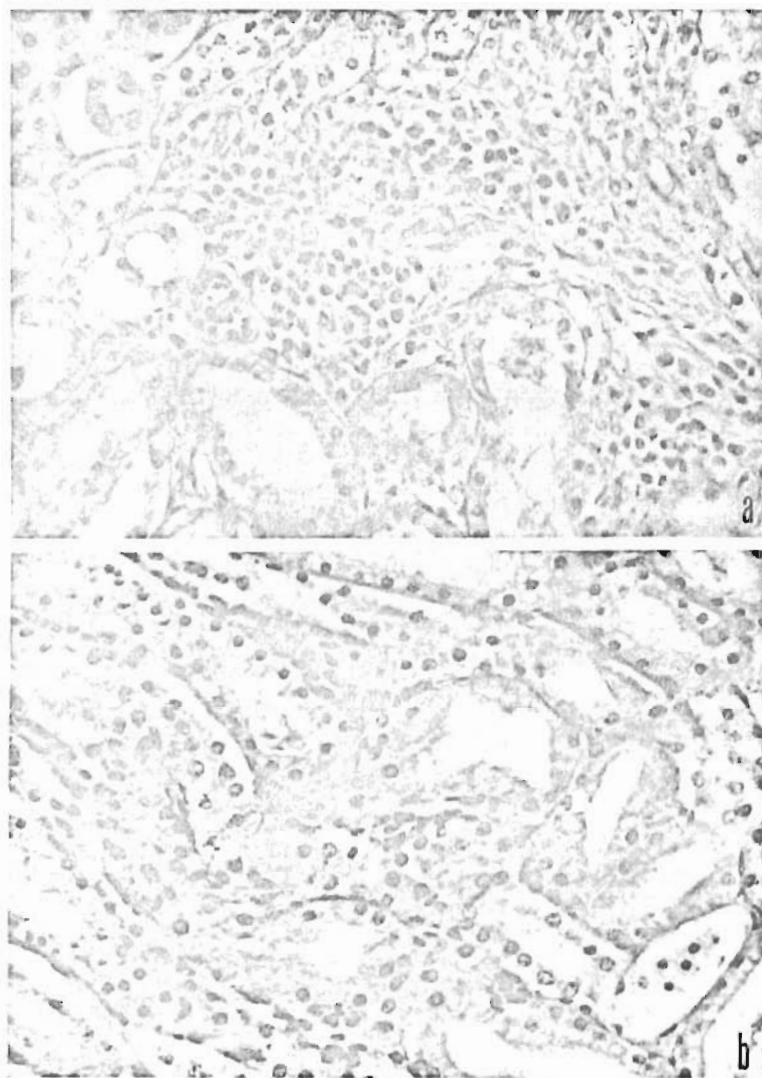

FIG. 7. Kidney: (a) plasmacytic aggregation,  $\times 97$ ; (b) tubular basement membrane activation,  $\times 97$ .

primarily of small round deeply basophilic lymphocytes and occasional reticulum cells. The adjacent cortical area and medullary cords revealed a loose pattern of plasmacytes and larger similar but irregular plasmacytoid cells. In addition, significant numbers of small round lymphocytes and a small number of nonphagocytizing reticulum cells were present. The congested sinusoids contained many macro-

phagic reticulum cells, se and/or adventitial prolife

By the eighth day, re were completely absent ( posed of densely packed previously abundant lyn within sinusoids and lyr cells occasionally actively

**Kidney:** Within 4 da macytoid cells were seen principally cortical. At t

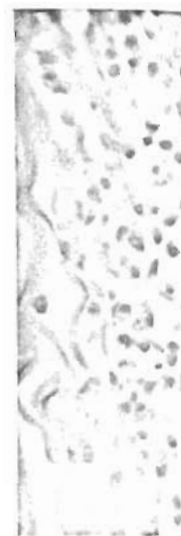

FIG. 8. Per

lial and adventitial proli during the first 6 to 7 da At this time definite ar centuation of nuclei in and periadrenal suppo proliferation with perivas

**Lung:** After 4 days, nine cells in thickness, with a hyperchromatic : bizarre giant cells were areas of hyaline thicken

Mononuclear cell infil supportive tissue and al

**Bone marrow:** Post- animals surviving more

phagic reticulum cells, some of which contained hemosiderin. Definite endothelial and or adventitial proliferation was present.

By the eighth day, recession of follicles had progressed, and occasionally these were completely absent (Fig. 6a). The thin cortex and medullary cords were composed of densely packed plasmacytes and larger plasmacytoid cells (Fig. 6b). The previously abundant lymphocytes were greatly decreased in number. The cells within sinusoids and lymphatic channels were almost exclusively large reticulum cells occasionally actively phagocytic and often with PAS positive cytoplasm.

*Kidney:* Within 4 days small focal aggregates of plasmacytes and large plasmacytoid cells were seen in the periglomerular and perivascular areas. These were principally cortical. At this time occasional vessel wall edema was noted. Endothe-

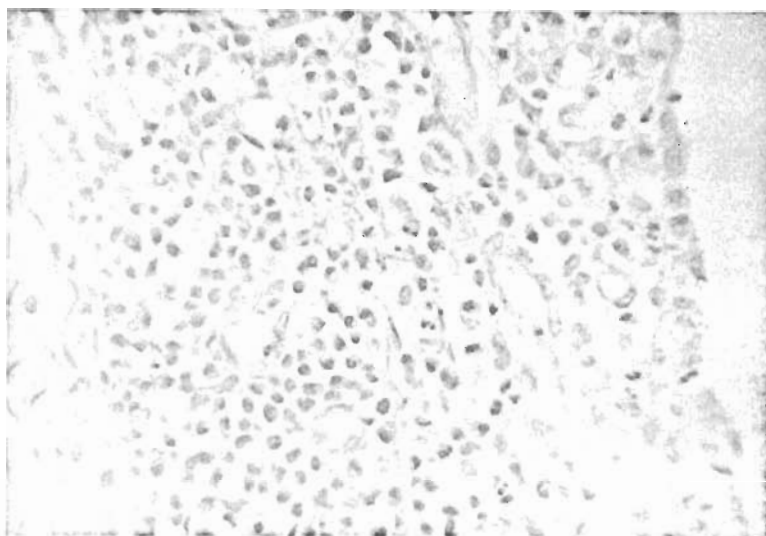

FIG. 8. Perirenal plasmacytic and mononuclear infiltration,  $\times 97$ .

lial and adventitial proliferation occurred. The cellular aggregates developed slowly during the first 6 to 7 days after which cellular reaction was quite marked (Fig. 7a). At this time definite areas of thickening of tubular basement membrane and accentuation of nuclei in this area were noted (Fig. 7b). Concomitantly, perirenal and periadrenal supportive tissue demonstrated capillary engorgement and/or proliferation with perivascular aggregation of plasmacytes and lymphocytes (Fig. 8).

*Lung:* After 4 days, alveolar wall proliferation, diffusely or as nodules three to nine cells in thickness, occurred. These cells were ovoid or spindle-form frequently with a hyperchromatic nucleus. Mitoses were infrequently present. Multinucleated bizarre giant cells were irregularly formed in the alveolar wall (Fig. 9). Occasional areas of hyaline thickening of the alveolar wall were present.

Mononuclear cell infiltrate, predominantly plasmacytic, involved the peribronchial supportive tissue and alveolar walls.

*Bone marrow:* Post-mortem bone marrow studies were performed routinely on animals surviving more than 4 days. All revealed increased plasmacytes (Fig. 10).

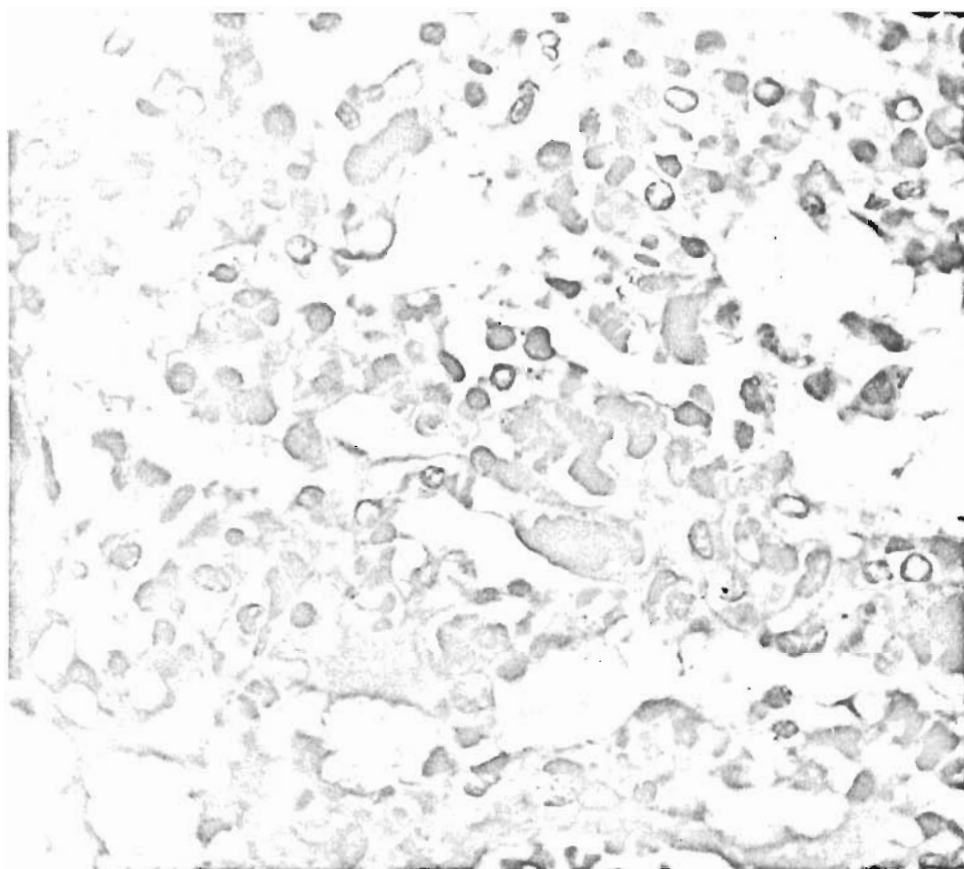

FIG. 9. Lung. Focal alveolar wall proliferation, mononuclear cell infiltrate and giant cell formation,  $\times 225$ .

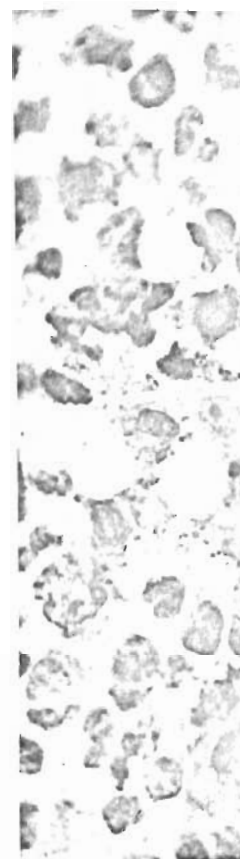

FIG.

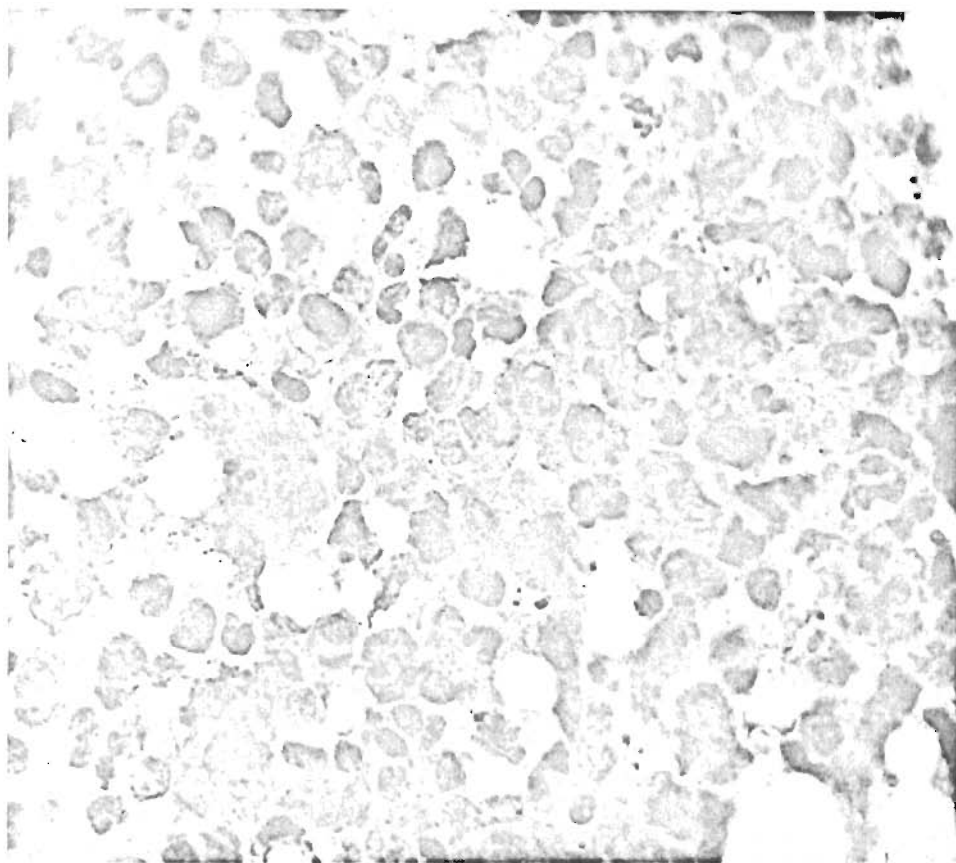

FIG. 10. Bone marrow. Note increased plasmacytes,  $\times 392$ .

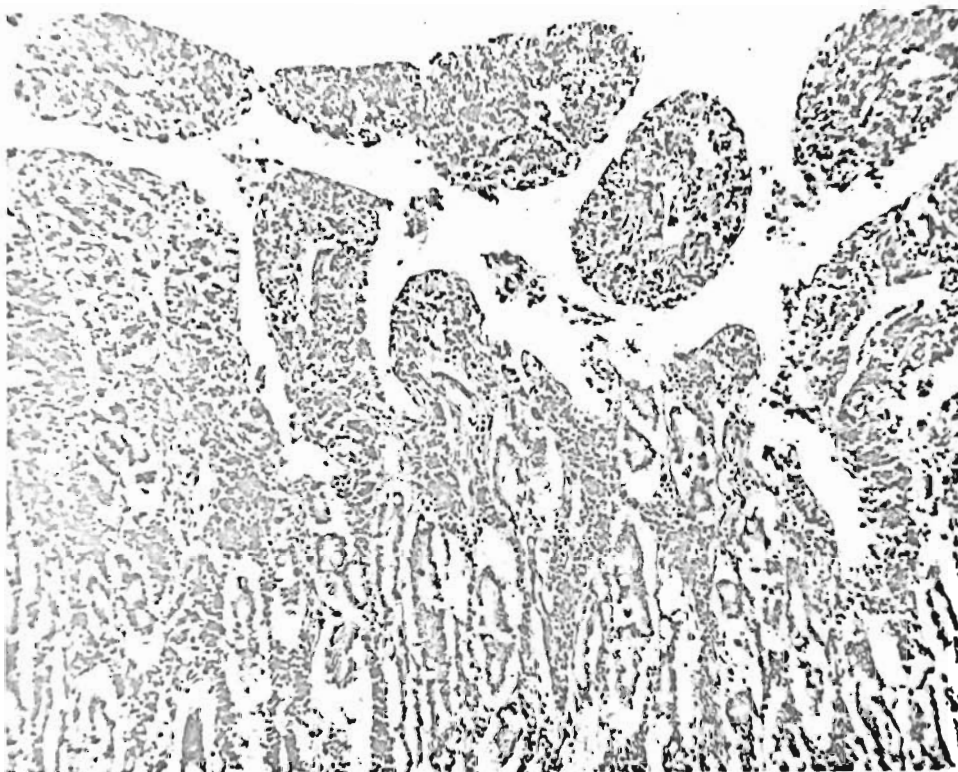

FIG. 11. Small intestine. Mucosal slough and mononuclear infiltration,  $\times 42$ .

*Gastrointestinal tract*  
 small intestine was a  
 tion of plasmacytes at  
 The plasmacytic infiltra  
 11). The submucosal  
 with areas of interstit  
 ulcers were present in  
 perforation had occur

*Other organs and*  
 arteries and veins, a  
 revealed small myocar  
 and similar to those  
 survivors the infarcts  
 lowed by minimal infi

The occurrence of  
 donor organ is unif  
*et al.*, 1960), kidney  
 liver (Moore *et al.*,  
 infiltrate is seen in fr  
 this cellular accumul  
 functional deteriorati  
 early as the fifth day

The origin of the  
 homograft has been  
 (1953), working wit  
 donor and not in the  
 the host. Hume *et al.*  
 ever, that kidneys ho  
 of infiltrate. The l  
 thought by Hume *et al.*  
 origin and not indic  
 (1960) showed tha  
 prompt appearance o  
 host.

Contemporary ex  
 strengthened our bel  
 primarily of host ori  
 24 hours before tr  
 mononuclear infiltra  
 were untreated.

If the cellular infi  
 of the similar infil  
 nodes, bone marrow  
 scribed with most l

*Gastrointestinal tract:* Congestive changes with associated mucosal slough of the small intestine was a constant finding regardless of survival time. Mucosal infiltration of plasmacytes and less numbers of lymphocytes was present in all animals. The plasmacytic infiltrate increased to a maximum at the fourth to fifth day (Fig. 11). The submucosal and muscularis of the entire tract was markedly congested with areas of interstitial edema. Single or multiple discrete punched out duodenal ulcers were present in many animals surviving more than 4 days; and in some dogs perforation had occurred.

*Other organs and tissues:* Adrenal gland parenchyma, skeletal muscle, large arteries and veins, and skin revealed no significant alterations. Numerous dogs revealed small myocardial infarctions which were often limited to the right ventricle and similar to those provoked in control animals. Initially in the 10- to 24-hour survivors the infarcts were characterized by focal necrosis. This typically was followed by minimal infiltrate with early organization evidenced in the longer survivors.

### DISCUSSION

The occurrence of mononuclear, lymphocytic and plasmacytic infiltrates in the donor organ is uniformly cited in early phases of whole organ [spleen (Moore *et al.*, 1960), kidney (Dempster, 1953; Hume *et al.*, 1960; Simonsen *et al.*, 1953), liver (Moore *et al.*, 1960; Starzl *et al.*, 1961)] homotransplantation. A similar infiltrate is seen in freegrafts of skin (Medawar, 1944). After the third to fifth day, this cellular accumulation becomes accelerated. Various degrees of parenchymal and functional deterioration occur. Histologic evidence of rejection is well established as early as the fifth day.

The origin of the mononuclear, lymphocytic and plasmacytic accumulation in the homograft has been of considerable interest. Simonsen *et al.* (1950) and Dempster (1953), working with renal transplants, suggested that these cells originated in the donor and not in the host and represented an effort of the kidney transplant to reject the host. Hume *et al.* (1960) and Mannick *et al.* (1959) recently showed, however, that kidneys homotransplanted for long periods to irradiated hosts were devoid of infiltrate. The lack of donor organ infiltrate under these circumstances was thought by Hume *et al.* (1960) to be strong evidence that the infiltrate is of host origin and not indicative of a graft versus host reaction. Conversely, Hume *et al.* (1960) showed that massive irradiation of the donor kidney did not prevent the prompt appearance of a mononuclear infiltrate after homotransplantation to a normal host.

Contemporary experience in this laboratory (Starzl *et al.*, 1962a) has also strengthened our belief that the cellular infiltrate in the rejecting liver homograft is primarily of host origin. Donor livers were subjected to 1000-1200 r irradiation 18 to 24 hours before transplantation to normal hosts. The tempo and character of mononuclear infiltration in these grafts was no different than when the donor tissues were untreated.

If the cellular infiltrate in the liver graft is of host origin, what is the explanation of the similar infiltrates to be found in a variety of host tissues, including lymph nodes, bone marrow, lung, and kidney? These host changes have not been described with most homografts, and have only been seen after whole organ hepatic



(Starzl *et al.*, 1961) or multiple organ (Starzl *et al.*, 1962b) homotransplantation. Considerable evidence indicates that these changes are part of a host response to the massive antigenic stimulus of a bulky graft. The cellular aggregation is limited to those tissues known to have a reticuloendothelial potential. The involved tissues do not undergo functional deterioration as would be expected in a graft versus host reaction. Finally, immunologic paralysis of the donor liver by irradiation with 1000 to 1200 r does not abolish the host response (Starzl *et al.*, 1962a).

The demonstration of generalized host reticuloendothelial participation in the rejection of large homografts provides a link between the rejection process and certain other hypersensitivity phenomena. For example, Bjornboe and Gormsen (1943) have shown that prolonged and intense stimulation with bacterial and protein antigens evokes a generalized reticuloendothelial response similar to that seen with liver homografts, and these observations have been extended by Kojima (1960) to include lipid antigens. In their experiments, Bjornboe and Gormsen (1943) showed a correlation between host reticuloendothelial activity and increases in gamma globulin, and concluded that the plasma cell aggregates were the chief source of this protein fraction. Working with liver transplants, Kukral *et al.* (1961) have shown a similar rise in gamma globulin during the rejection phase.

#### SUMMARY

Homotransplanted livers in dogs developed mononuclear, lymphocytic and plasmacytic infiltration and hepatic cell degeneration roughly paralleling survival time.

Extensive histologic alterations of host reticuloendothelial structures occurred. Proliferation and infiltration of mononuclear cells, principally plasmacytes, were noted in lung, kidney, perirenal supportive tissue, bone marrow, and lymph nodes. Lymph nodes, in addition, were characterized by cortical and follicular depletion. These changes were considered to represent extensive host reticuloendothelial mobilization coincident to liver homotransplant rejection. The relation between these alterations and those found in other hypersensitivity states is discussed.

#### REFERENCES

- BJORNBOE, M., and GORMSEN, H. (1943). Experimental studies on the role of plasma cells as antibody producers. *Acta Pathol. Microbiol. Scand.* **20**, 649-692.
- DEMPSTER, W. J. (1953). Kidney homotransplantation. *Brit. J. Surg.* **40**, 447-465.
- HUME, D. M., JACKSON, B. T., ZUKOSKI, C. F., LEE, H. M., KAUFFMAN, H. M., and EGDAHL, R. H. (1960). The homotransplantation of kidneys and of fetal liver and spleen after total body irradiation. *Ann. Surg.* **152**, 354-373.
- KOJIMA, M. (1960). Morphologic changes accompanying RES stimulation. *Ann. N.Y. Acad. Sci.* **88**(1), 196-202.
- KUKRAL, J. C., LITTLEJOHN, M. H., BUTZ, G. W., JR., and STARZL, T. E. (1961). Biochemical studies of the homotransplanted canine liver. *Surg. Forum* **12**, 112-113.
- MANNICK, J. A., LOCHTE, H. L., JR., ASHLEY, C. A., THOMAS, E. D., and FERREBEE, J. W. (1959). A functioning kidney homotransplant in the dog. *Surgery* **46**, 821-828.
- MEDAWAR, P. B. (1944). Behavior and fate of skin autografts and skin homografts in rabbits. *J. Anat.* **78**, 176-199.
- MOORE, F. D., WHEELER, H. B., DEMISSIANOS, H. V., SMITH, L. L., BELANKURA, O., ABEL, L. K., GREENBERG, J. B., and DAMMIN, G. J. (1960). Experimental whole organ transplantation of the liver and of the spleen. *Ann. Surg.* **152**, 374-387.
- SIMONSEN, M., BUEMANN, J., GAMMELTOFT, A., JENSEN, F., and JORGENSEN, K. (1953). Biological incompatibility in kidney transplantation in dogs. I. Experimental and morphologic investigations. *Acta Pathol. Microbiol. Scand.* **32**, 1-35.

STARZL, T. E., KAUPP, R.  
Reconstructive pro-  
postoperative role of  
STARZL, T. E., KAUPP, R.  
rejection of the tran-  
STARZL, T. E., BUTZ, G.  
effect of host and gr  
STARZL, T. E., KAUPP, R.  
Homotransplantation

- STARZL, T. E., KAUPP, H. A., JR., BROCK, D. R., LAZARUS, R. E., and JOHNSON, R. V. (1960).  
Reconstructive problems in canine liver homotransplantation with special reference to the  
postoperative role of hepatic venous flow. *Surg. Gynecol. Obstet.* **111**, 733-742.
- STARZL, T. E., KAUPP, H. A., JR., BROCK, D. R., and LINMAN, J. W. (1961). Studies on the  
rejection of the transplanted homologous dog liver. *Surg. Gynecol. Obstet.* **112**, 135-144.
- STARZL, T. E., BUTZ, G. W., JR., BROCK, D. R., LINMAN, J. T., and MOSS, W. T. (1962a). The  
effect of host and graft irradiation on canine liver homotransplants. (In press.)
- STARZL, T. E., KAUPP, H. A., JR., BROCK, D. R., BUTZ, G. W., and LINMAN, J. W. (1962b).  
Homotransplantation of multiple visceral organs. *Am. J. Surg.* **103**, 219-229.