

Iatrogenic Alterations of Immunologic Surveillance in Man and Their Influence on Malignancy

T. E. STARZL, I. PENN, C. W. PUTNAM, C. G. GROTH & C. G. HALGRIMSON

The surveillance hypothesis of the immunologic control of malignancy has far-reaching clinical implications, of which two major and essentially opposite ones will be considered in this communication. The first concerns the growth of tumors in patients with surveillance failure. From the premise of Burnet (1957, 1963, 1967, 1970) and Thomas (1959), it could have been predicted and was (Thomas 1959, Starzl 1964b, Schwartz *et al.* 1966) that an increased incidence of *de novo* tumors would develop in people with naturally occurring immunologic deficiency diseases or in patients whose immune reactivity was deliberately depressed in order to permit their acceptance of organ homografts. The hazard of malignancy consequent to spontaneous deficiency is so well known (Page *et al.* 1963, Green *et al.* 1966, Dent *et al.* 1968, Huber 1968) that it will not be reviewed here. However, the analogous data in iatrogenically immunosuppressed transplant recipients that have accumulated since 1968 will be brought up to date. In addition, some comments will be made about the accidental transplantation of tumors to immunologically depressed humans and about the growth of metastases or residual tumor under these same conditions.

Department of Surgery, University of Colorado School of Medicine, and the Denver Veterans Administration Hospital, Denver, Colorado, 80220, U.S.A.

This work was supported by research grants from the Veterans Administration, by grants RR-00051, and RR-00069 from the general clinical research centers program of the Division of Research Resources, National Institutes of Health and by grants AI-10176-01, AI-AM-08898, AM-07772, GM-01686, HE-09110 of the United States Public Health Service.

The second general topic of this report, and a far more interesting one from a therapeutic point of view, is the expectation that the artificial endowment of immunologic surveillance in a patient whose natural defense system had failed to prevent neoplasia might then have an inhibitory or even destructive effect upon the established growth. Of course, a necessary condition to evaluate this latter possibility is the successful transplantation of immunologically competent tissue such as spleen or bone marrow while at the same time avoiding the kind of fatal graft-versus-host reaction that has defeated essentially all efforts at bone marrow grafting for whatever purpose except between a few HL-A identical siblings. As a first step toward this previously unattainable goal, suggestions will be made for the application to the bone marrow problem of immunosuppressive regimens that have been evolved in the successful transplantation of whole organs such as the kidney, liver, and heart.

IMMUNOSUPPRESSION AND DE NOVO MALIGNANCIES

Although it was hardly surprising when it occurred, a convincing association between immunosuppression and new malignant neoplasms was not claimed until European and American meetings held respectively in March and April 1968 (Starzl *et al.* 1969, Starzl 1968). Prior to the first of these conferences, two reticulum cell sarcomas had been observed in our own patients and an anaplastic neoplasm (later judged to be a carcinoma) had been contributed to us by Dr. Claude Hitchcock of Minneapolis; in discussion of the paper from the floor, Woodruff added another reticulum cell sarcoma from his Edinburgh experience. By the time of the second meeting in Boston less than a month later, a third lymphoma had been encountered in our series. The five cases were discussed again at a Dundee, Scotland, cancer symposium on 31 May, 1968, and as a consequence were reported in an Annotation in *The Lancet* (1968).

When the subject was covered again the following September at the International Transplantation (Penn *et al.* 1969) and Sixth National Cancer (Starzl *et al.* 1970c) meetings, additional examples of both mesenchymal and epithelial malignancy were added from our own institution or were mentioned by interested audience members making the case total up to 13 (McKhann 1969). Since then, an unofficial registry of *de novo* malignancies has been kept in Denver to which observations have been fed in from all over the world and summarized on several occasions (Penn *et al.* 1969, 1971, Penn 1970, Penn & Starzl 1970, Starzl *et al.* 1970b). The following remarks will be based partly upon this donated material, partly upon the

TABLE
De novo malignancies in kidney transplant

No.	Age at time of transplantation	Immunosuppression						
		Sex	Donor	Sple-nectomy	Thy-mectomy	Aza-thioprine	Pred-nisone	ALG
1	37	F	Unrelated living donor	Yes	Yes	Yes	Yes	No
2	40	M	Unrelated living donor	Yes	No	Yes	Yes	No
3	39	M	Brother	Yes	Yes	Yes	Yes	No
4	40	M	Unrelated living donor	Yes	Yes	Yes	Yes	No
5	43	M	Uncle	Yes	No	Yes	Yes	Yes
6	30	M	Brother	Yes	Yes	Yes	Yes	No
7	34	M	Sister	Yes	No	Yes	Yes	No
8	44	F	Sister	Yes	No	Yes	Yes	Yes
9	22	M	Cousin	Yes	No	Yes	Yes	No
10	26	F	Father	Yes	No	Yes	Yes	No
11	17	F	Father	Yes	No	Yes	Yes	Yes
12	30	M	Brother	Yes	No	Yes	Yes	Yes
13	14	M	Mother	Yes	No	Yes	Yes	Yes
14	23	M	Father	Yes	Yes	Yes	Yes	No
15	20	F	Father	Yes	No	Yes	Yes	Yes

published reports of some of these cases from other institutions (Doak *et al.* 1968, Zukoski *et al.* 1968, Deodhar *et al.* 1969, Siegel *et al.* 1969, Kay *et al.* 1970, Pritzker *et al.* 1970, Simmons *et al.* 1970, Tallent *et al.* 1971, Walker *et al.* 1971) but principally upon the study of patients in our own transplantation program.

I

recipients at the University of Colorado

Type of tumor	Time after trans-plantation (months)	Organs involved	Outcome
Squamous cell carcinoma <i>in situ</i>	50	Cervix of uterus	Alive, no recurrence after hysterectomy
Superficial squamous cell carcinoma	66	Lower lip	Alive, no recurrence following excision
Superficial squamous cell carcinoma	36	Lower lip	Alive, no recurrence following excision
Squamous cell carcinoma	32	Skin of ear	No recurrence after excision, died of other causes
Basal cell carcinoma	33	Nasolabial fold	Alive, no recurrence following excision
Basal cell carcinoma	75	Nasolabial fold	Alive, no recurrence following excision
Squamous cell carcinoma	74	Both forearms, right arm, scalp	No recurrence after excision, died of other causes
Moderately differentiated adenocarcinoma	31	Lung	Cancer was incidental finding at autopsy
Squamous cell carcinoma	78	Left hand	Alive, no recurrence following excision
Squamous cell carcinoma <i>in situ</i>	65	Cervix of uterus	Alive, no recurrence following excision
Squamous cell carcinoma <i>in situ</i>	51	Cervix of uterus	Alive, no recurrence following excision
Superficial squamous cell carcinoma	36	Face (3 areas)	Alive, no recurrence following excision
Reticulum cell sarcoma	5½	Brain	Died of tumor
Reticulum cell sarcoma	30	Thyroid, liver, lung, stomach, prostate, pituitary, skin, psoas muscle	Died of tumor
Unclassified lymphoma	7	Brain	Alive, no recurrence following radiotherapy

University of Colorado Series

It will be useful to record our own experience with post-transplantation neoplasia separately from that collected on a cooperative basis from elsewhere. For one thing, an accurate idea of the true incidence and severity of the problem cannot be obtained from the world experience, since neither

TABLE II
University of Colorado, de novo malignancies

	Group	
	I	II
<i>Total number of patients</i>	195	111
Related donor	141	90
Non-related donor, living	35	0
Non-related donor, cadaver	19	21
<i>Patients with malignancies</i>	15	0
Related donor	12	0
Non-related donor	3	0
<i>Number of patients surviving more than 4 months</i>	154	92
<i>Incidence of malignancy</i>		
In all patients	7.7 %	0 %
In patients surviving more than 4 months	9.7 %	0 %

the exact number of malignancies nor the numbers of patients at risk at various postoperative times are known. Moreover, there has been an obvious great variability in therapy from center to center, and it has not been easy to assess accurately or even to know about all the details of treatment. These limitations do not apply to our own series of patients (Table I).

Case Material and Immunosuppression. Our experience has been subdivided into two fractions according to whether the potential follow-up was greater or less than 3 years. Group I consisted of 195 consecutive recipients who were given renal homografts between November 1962 and 1 July 1968 (3 to 8 $\frac{2}{3}$ years ago). Group II comprised 111 patients treated between 1 July 1968 and 1 January 1971 (6 months to 3 years ago).

The patients in Group I treated 5 years or longer ago had immunosuppression with a double drug program of azathioprine and prednisone (Starzl 1964b). All patients treated since June 1966, including the last members of Group I as well as all the recipients in Group II had horse ALG added as a third agent in what has been termed the triple drug regimen (Starzl 1969). Splenectomy was carried out in more than 90 per cent of cases of both groups, being omitted only in some of the cadaveric transplantations. Thymectomy was carried out in 36 patients of Group I prior to transplantation and at some time during the first year after transplantation in an additional 9 (Starzl *et al.* 1970b).

Incidence of Malignancy. Fifteen of the 195 consecutive recipients in

TABLE III
De novo malignancies at University of Colorado and in collected series

	University of Colorado	All other	Total
Average age of patient (years)	30.6	33.0	32.3
Average time of appearance of tumor (months after transplantation)	44.6	25.0	30.1
Splenectomy	15/15	8/42	23/57
Thymectomy	5/15	0/42	5/51
ALG treatment	6/15	10/42	16/57

Group I developed malignant tumors for an uncorrected incidence of 7.7 per cent (Table II). The incidence of the complication was approximately the same after unrelated (3/54) as opposed to related transplantation (12/141).

Since 41 of the 195 patients of Group I died in less than 4 months, before they were exposed to a significant hazard of neoplasia, the actual number at risk was only 154. Within this culled series, the corrected incidence (15/154) was an extraordinary 9.7 per cent (Table II). Taken uncritically, this figure could be interpreted as being so high as to virtually cancel the usefulness of organ transplantation. However, as will be mentioned later, the majority of the tumors were easily treated. Only 2 of the patients died from the malignancy, both with reticulum cell sarcoma (Table I, Cases 13 and 14).

Moreover, not a single additional example of *de novo* malignancy has been encountered in the more recently treated 111 patients of Group II (Table II). If all the cases of Groups I and II are combined, the uncorrected incidence of malignant neoplasia is 4.9 per cent and excluding patients who died in the first 4 months, it corrects to 6.1 per cent.

The rate of tumor development in our combined series of generally young transplantation patients (3½ to 50 years, average approximately 28 years) compares with a yearly incidence of 58 per 100,000 (0.058 per cent) in a general East Coast population* of a comparable age range (Doll *et al.* 1966). In the foregoing state-wide statistics, carcinomas *in situ* were excluded. In our transplant series 3 of the 15 malignancies were of this kind. Omitting these, the incidence of malignant disease in the 306 patients of the combined Groups I and II is 3.9 per cent.

The Timing of the Malignancies. As already mentioned, all 15 cases of

* Cancer Registry, State of Connecticut, 1960 to 1962. The statistics from New York are essentially the same.

de novo malignancy occurred in the patients of Group I. The diagnoses were made (Tables I and III) from 5½ to 78 months after transplantation (average 44.6 months) when the patients were 15 to 47 years old (average 34.4). Only 2 malignancies were identified within the first year (Cases 13 and 15), 6 more occurred in the second and third years (Cases 3-5, 8, 12 and 14), and the other 7 developed after from 50 to 78 months. The 3 most serious neoplasms, 2 reticulum cell sarcomas (Cases 13 and 14) and one lymphoma of unclassified type (Case 15), were the earliest to appear, after 5½, 30 and 7 months, respectively.

There has been no obvious explanation for the curious absence of additional *de novo* tumors in the Group II patients treated by transplantation under triple drug immunosuppression since July 1968.

Tumor Types and Organs Affected. In our original reports, the main attention was directed to the lymphoreticular neoplasms of which there were three. Three years later, there have been no new examples of such mesenchymal tumors which now constitute only 20 per cent of the case total. The other 12 patients (80 per cent) have had carcinomas (Table I) affecting in 11 instances the squamous epithelium of the lip, uterine cervix, and skin (especially that of the face and hand). Multiple primary skin cancers were found in two of these cases. The twelfth patient with an epithelial

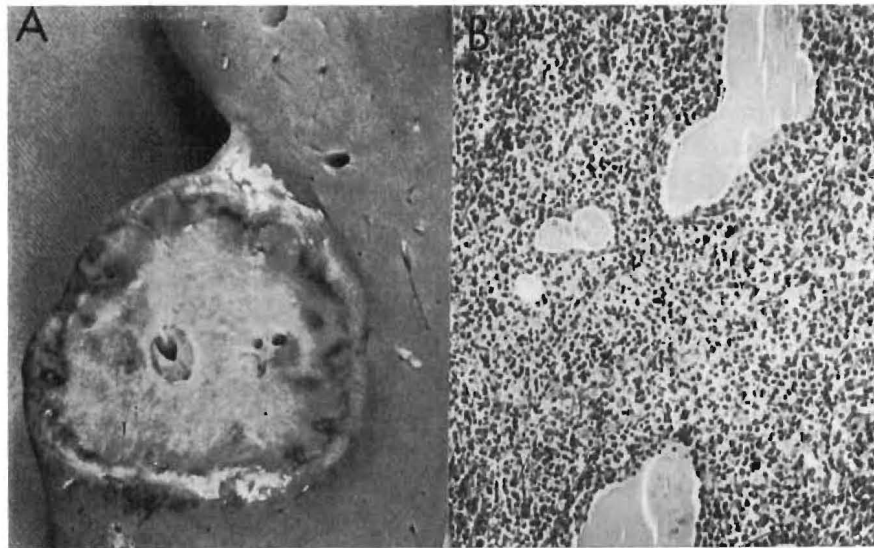

Figure 1. Disseminated reticulum cell sarcoma in a renal homograft recipient in our series (Table I, Case 14). A: This 5 cm nodule was one of several found in the liver. B: Malignant reticulum cells have massively infiltrated the thyroid, separating the follicles widely ($\times 80$). (By permission of *Transplant. Proc.* 1, 106, 1969.)

malignancy (Case 8) died of other causes and was found at autopsy to have a small adenocarcinoma of the lung.

Disseminated tumor (Figure 1) was found only in an organ recipient who had reticulum cell sarcoma in the brain, liver, lung, and five other locations (Table I, Case 14). The other reticulum cell sarcoma (Case 13) and an unclassified lymphoma (Case 15) also involved the brain (Figure 2) but were confined to this organ.

Malignancies versus Immunosuppression. In experimental animals each of the main immunosuppressive agents, azathioprine (Casey 1968), prednisone (Foley & Silverstein 1951, Agosin *et al.* 1952, Toolan 1953, Baserga & Shubik 1954, Albert & Ziedman 1962), and ALG (Anigsten *et al.* 1966, Allison *et al.* 1967, Bremberg *et al.* 1967, Davis & Lewis 1967, Deodhar *et al.* 1968, Hellman *et al.* 1968, Hirsch & Murphy 1968, Fisher *et al.* 1969, Mandel & DeCosse 1969, Vredevoe & Hays 1969, Rabbat & Jeejeebhoy 1970) has been shown in animals either to (1) increase the incidence of

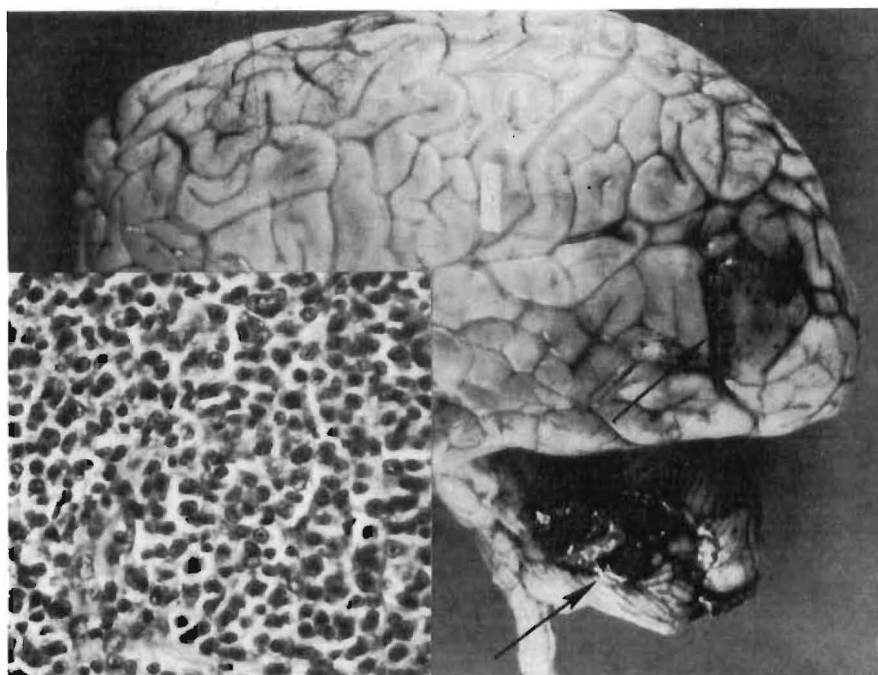

Figure 2. Case 15 in Colorado series (see Table I). Tumor nodules (arrows) in the left occipital lobe and cerebellum. The flattened gyri reflect increased intracranial pressure caused by the tumor. Insert - the large uniform cells with indistinct cytoplasm and round to oval nuclei are characteristic of reticulum cell sarcoma ($\times 350$). (By permission of *Transplant. Proc.* 1, 106, 1969.)

spontaneous, virus-induced, or chemically initiated tumors; (2) facilitate the ease with which malignant cells can be transplanted; or (3) accelerate metastatic growth. All of our patients received two of the aforementioned three agents, namely azathioprine and prednisone. On the other hand, the first 110 recipients were not given horse ALG, whereas the subsequent 196 were also administered the equine globulin. Although almost two-thirds of the patients thus were treated with the triple drug schedule, only 6 of the 15 *de novo* malignancies developed under these conditions, including one fatal reticulum cell sarcoma. The other 9 tumors, including the other lethal reticulum cell sarcoma were distributed throughout the minority of recipients who were given only azathioprine and prednisone.

On the basis of these data, it is clear that ALG has not made a unique contribution to the complication of post-transplantation neoplasia. If anything, the problem has actually seemed less since the introduction of ALG, something which might have been expected if, as has been described (Starzl *et al.* 1967, Starzl 1969), globulin therapy permitted better control of rejection along with reduction in the quantities of the other two agents required for chronic maintenance. In view of these findings, it is difficult to understand the origin of the widespread misconception that the incidence of tumors in the posttransplantation period has increased since the use of ALG.

Thymectomy (Martinez *et al.* 1962, Vandeputte *et al.* 1963, Miller *et al.* 1964, Grant & Miller 1965, Allison *et al.* 1967, Davis & Lewis 1967, Law 1969) has also been shown in animals to promote tumor growth. Amongst the first 110 consecutive transplant patients treated at the University of Colorado, there were 45 whose thymus gland was excised. Five cases of *de novo* malignancies came from this special subpopulation, including a fatal reticulum cell sarcoma. However, there were four malignancies including the other lethal reticulum cell sarcoma in the 65 non-thymectomized recipients who were treated with transplantation during the same era of our experience. An authoritative opinion about the role of thymectomy in causing this complication in humans cannot be given, since the differences in incidence are not statistically significant.

Splenectomy as a factor in oncogenesis could not be studied from our experience since there were too small a number of non-splenectomy controls.

Treatment and Prognosis. Both of the patients with reticulum cell sarcoma died. In Case 14, the diagnosis was not made until autopsy. The other patient (Case 13) died a few days after craniotomy and biopsy.

The diagnosis in the recipient with an unclassified lymphoma was made by biopsy of the diencephalic lesion (Figure 3) with a stereotaxic instrument. The tumor was then irradiated with 5,650 rads. In addition, immunosuppressive therapy was lightened, despite which renal graft rejection did not

follow (Figure 4). Except for some residual neurological impairment, she is well three years later, still with function of her transplanted kidney.

Three patients with epithelial tumors also died, but from complications of uremia or vascular disease rather than from cancer. Two of these three recipients had squamous cell carcinomas of the skin (Cases 4 and 7) that



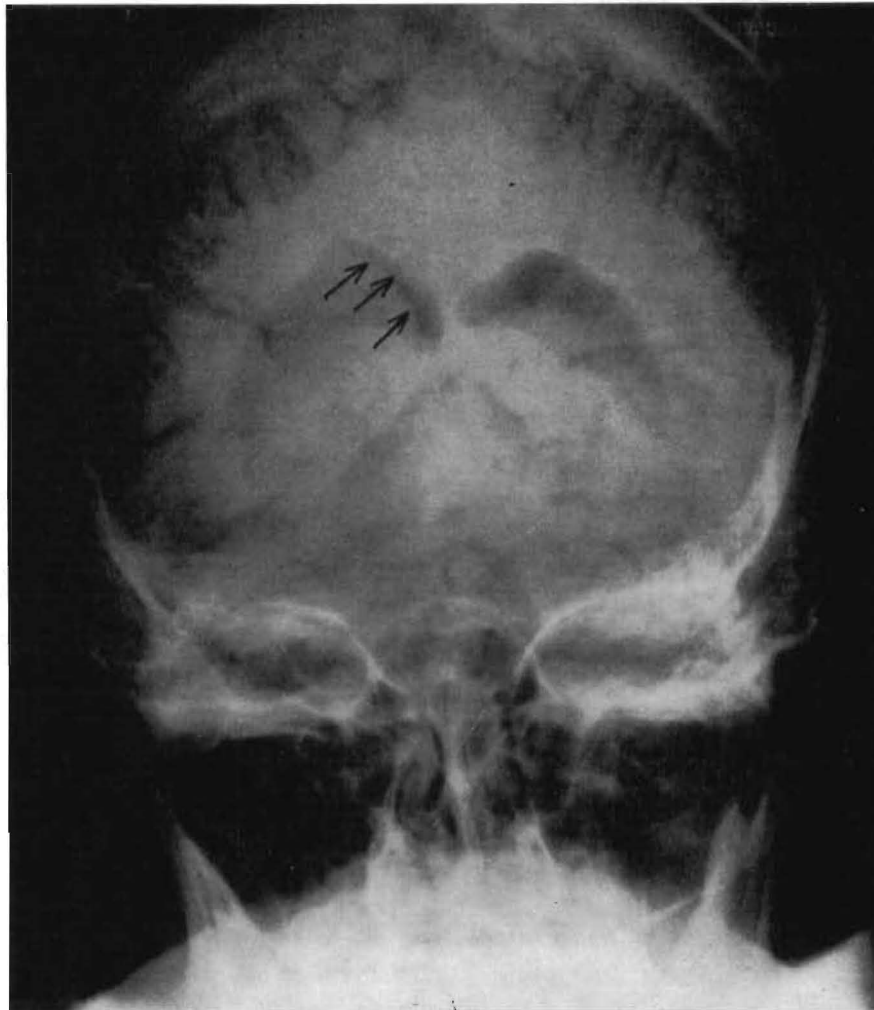

Figure 3. Pneumoencephalogram in a 20-year-old woman who had been treated with renal homotransplantation a few months previously. Progressive hemiparesis had developed postoperatively. A mass was found, protruding into the right lateral ventricle. This was biopsied with stereotaxic apparatus and found to be a plasmacytoma. (By permission of *Radiology* 95, 1, 1970.)

were completely excised. The third patient (Case 8) was the one with an incidental carcinoma of the lung found at autopsy.

The other nine recipients with *de novo* epithelial malignancies were all successfully treated by standard and relatively conservative excisions. With follow-ups of 1 month to 2 years there have been no recurrences.

Cases from Other Transplantation Centers

Data concerning additional *de novo* malignancies in one cardiac and 41 renal homograft recipients have been collected from transplantation centers throughout the world. These are summarized in Table IV. As in the Colorado series, the patients tended to be young (age range 8 to 58 years, average 33 years) and all had received immunosuppression with azathioprine and prednisone.

However, there were some quantitative differences between the local and collected series. For example, 21 of the contributed 42 cases (50 per cent) had some type of mesenchymal tumor, of which the most common by far was reticulum cell sarcoma, whereas mesenchymal malignancies accounted for only 3 of 15 of the Colorado cases (20 per cent). The disparity prob-

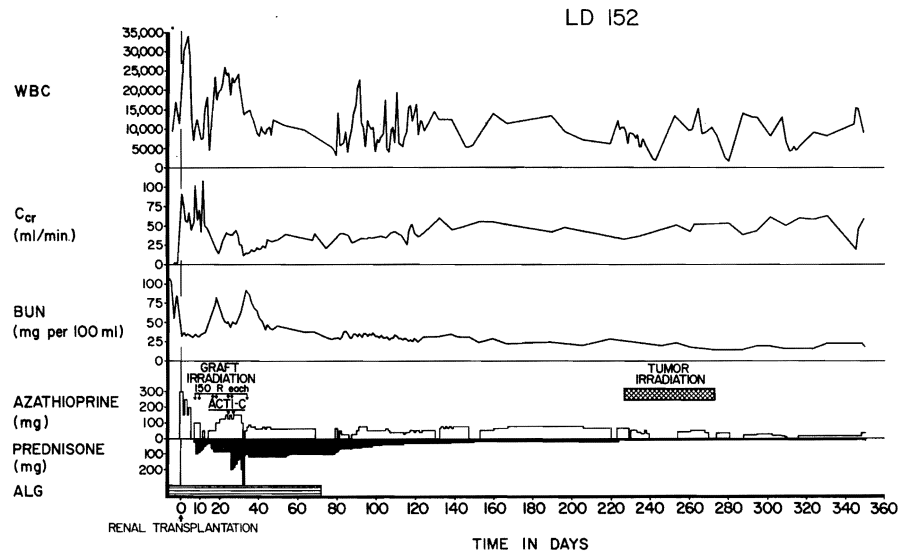

Figure 4. The clinical course of the patient whose pneumoencephalogram is shown in Figure 3. When the diencephalic tumor was diagnosed, immunosuppression was drastically reduced, and the intracranial neoplasm was irradiated with a total of 5,650 R. Kidney function was well maintained, and tumor growth is apparently arrested since the patient has been well for more than three subsequent years. (By permission of *Transplant. Proc.* 1, 106, 1969.)

ably represents a reporting artifact in that there would be a tendency to report only the more florid and lethal malignancies to the registry with the dismissal of many skin tumors or *in situ* carcinomas of the cervix as relatively unimportant.

As in our own cases, highly malignant tumors have tended to occur much earlier after transplantation than the relatively low grade lesions of skin, lip, and uterine cervix. Consequently, the average time of appearance of the tumor after transplantation in the 42 cases from other institutions was only 25 months as compared with 44.6 months in the Colorado series. The higher proportion of exceptionally malignant tumors also accounted for the relatively poor prognosis in the collected cases, only 12 of the 42 patients surviving at the time of reporting as compared with a 10 of 15 current survival in our own patients.

Other differences between the Colorado and the world series reflect primarily variations in management from institution to institution (Table III). Splenectomy was performed in all of our malignancy cases but in only 8 of 42 from elsewhere. The thymus gland had been removed from 5 of the 15 Colorado patients but not from any in the world series. ALG was given in 6 of 15 (40 per cent) of our cases and in only 10 of 42 (24 per cent) from other centers.

An unusual feature of the lymphomas both in the Colorado and the world series was the frequency with which the brain was involved. Of a total of 22 lymphomas (reticulum cell, Kaposi's, and unclassified) in the combined series, the brain was involved in 11, and was the only organ affected in 8 of these patients (Schneck & Penn 1971).

IMMUNOSUPPRESSION AND THE ACCIDENTAL TRANSPLANTATION OF TUMORS

It was originally proposed by Burnet (1957) that the individuality of tumor cells, which allows their recognition as foreign, might be due to tumor-specific (T) antigens (Foley 1933, Gorer 1937, Prehn & Main 1957, Old & Boyse 1964, Southam 1964, Klein 1966, Isojima *et al.* 1969, Law 1969) not found in the normal host tissues. Such extra antigens are probably present on most if not all malignant cells but they are thought to be so weak that a surveillance mechanism that could detect them as 'non-self' must have exquisite discrimination. The presumed disruption of such a refined biologic apparatus by immunosuppression as an explanation for the *de novo* malignancies observed after transplantation is not difficult to envision.

TABLE
De novo malignancies in organ

No.	Transplant Center	Age at time of trans-plantation	Sex	Donor	Immunosuppression				
					Splenec-tomy	Thymec-tomy	Azathio-prine	Pred-nisone	ALG
1	Edinburgh, Scotland	26	F	Mother	No	No	Yes	Yes	Yes
2	Cleveland	32	M	Cadaver	No	No	Yes	Yes	Yes
3	Richmond	38	M	Cadaver	No	No	Yes	Yes	No
4	Auckland, New Zealand	34	M	a) Cadaver b) Cadaver c) Cadaver	No	No	Yes	Yes	No
5	Auckland, New Zealand	46	F	Cadaver	No	No	Yes	Yes	No
6	New York	18	M	Uncle	No	No	Yes	Yes	No
7	New York	36	M	Cadaver	No	No	Yes	Yes	No
8	Richmond	29	M	Brother	Yes	No	Yes	Yes	No
9	Little Rock, Arkansas	21	M	Father	Yes	No	Yes	Yes	No
10	San Francisco	39	F	Sister	Yes	No	Yes	Yes	No
11	Richmond	18	M	Father	Yes	No	Yes	Yes	No
12	New York	35	F	Cadaver	No	No	Yes	Yes	No
13	Boston	34	M	a) Cadaver b) Half-sister	No	No	Yes	Yes	No
14	Montreal	36	M	Cadaver	No	No	Yes	Yes	No
15	Israel	28	M	Cadaver	No	No	Yes	Yes	No
16	Israel	38	F	Cadaver	No	No	Yes	Yes	No
17	Oklahoma City	19	F	Cadaver	No	No	Yes	Yes	No
18	Chapel Hill*	39	M	Cadaver	No	No	Yes	Yes	Yes
19	Los Angeles	23	M	Cadaver	No	No	Yes	Yes	No
20	Chicago	52	M	Cadaver	No	No	Yes	Yes	No
21	San Francisco	24	M	1) Brother 2) Cadaver 3) Cadaver 4) Cadaver	Yes	No	Yes	Yes	No
22	Minneapolis	28	F	Brother	No	No	Yes	Yes	No

IV

transplant recipients at other centers

Type of tumor	Time after trans-plantation (months)	Organs involved	Outcome	Contributing physician
Reticulum cell sarcoma	25	Lymph nodes, pleura, spleen, liver, ovary, adrenal, bone marrow, and transplanted kidney	Dead	Prof. M. Woodruff
Reticulum cell sarcoma	22	Buttock, lungs, aortic lymph nodes	Dead	Dr. S. D. Deodhar
Reticulum cell sarcoma	31	Lung, aortic lymph nodes	Dead	Dr. J. Pierce
Reticulum cell sarcoma	7	Tongue, esophagus, liver	Dead	Dr. P. Doak
Reticulum cell sarcoma	9	Brain	Dead	Dr. P. Doak
Reticulum cell sarcoma	9	Brain	Dead	Dr. R. Porro
Reticulum cell sarcoma	10	Brain	Dead	Dr. F. Veith
Reticulum cell sarcoma	67	Widespread lymph nodes, liver, vertebrae	Dead	Dr. H. Lee
Reticulum cell sarcoma	24	Brain	Dead	Dr. C. Araoz
Reticulum cell sarcoma	14	Brain, lungs	Dead	Dr. F. O. Belzer
Reticulum cell sarcoma	73	Widespread lymph nodes, liver, pancreas, bone marrow, meninges, bladder, testes, transplanted kidney, accessory spleen, sciatic nerve, lung	Dead	Dr. H. M. Lee
Visceral Kaposi's sarcoma	10	Lungs, esophagus, stomach, urinary bladder, mediastinal and abdominal lymph nodes	Dead	Dr. J. H. Siegel
Leiomyosarcoma	47	Stomach, perigastric lymph node, peritoneum, bowel, liver, lungs, vertebrae and ribs	Dead	Dr. R. E. Wilson
Leiomyosarcoma	51	Small bowel, liver, pancreas	Dead	Dr. L. D. MacLean
Kaposi's sarcoma	9	Skin, mucosa of mouth	Alive	Dr. B. Myers
a) Reticulum cell sarcoma	9	a) Brain	Alive	Dr. B. Myers
b) Kaposi's sarcoma		b) Skin	Alive	Dr. B. Myers
Reticulum cell sarcoma	13	Lungs, liver, spleen, rectum, transplanted kidney, mesentery, bone marrow	Dead	Dr. Y. Muto
Synovial sarcoma	12	Right popliteal fossa, lungs, liver, small bowel	Dead	Dr. W. B. Blythe
Unclassified lymphoma	46	Brain	Dead	Dr. R. Goldman
Reticulum cell sarcoma	7½	Brain	Dead	Dr. N. Levine
Reticulum cell sarcoma	41	Brain, cervical lymph nodes	Dead	Dr. F. O. Belzer
Squamous cell carcinoma <i>in situ</i>	30	Cervix of uterus	Alive, no recurrence after hysterectomy	Dr. R. L. Simmons (cont.)

TABLE IV (cont.)

No.	Transplant Center	Age at time of trans-plantation	Sex	Donor	Immunosuppression				
					Splenec-tomy	Thymec-tomy	Azathio-prine	Pred-nisone	ALG
23	Montreal	38	F	Cadaver	No	No	Yes	Yes	Yes
24	Los Angeles	38	F	Mother	No	No	Yes	Yes	No
25	Richmond	33	F	Sister	No	No	Yes	Yes	No
26	Louisville	35	M	Brother	No	No	Yes	Yes	No
27	Los Angeles	27	M	Mother	No	No	Yes	Yes	No
28	Los Angeles	25	F	Brother	No	No	Yes	Yes	No
29	Minneapolis	27	M	Brother	Yes	No	Yes	Yes	No
30	Nashville	47	M	Cadaver	No	No	Yes	Yes	No
31	San Francisco	46	M	a) Son b) Cadaver	Yes	No	Yes	Yes	No
32	Minneapolis	16	F	Cadaver	No	No	Yes	Yes	No
33	Ghent, Belgium	53	F	Cadaver	No	No	Yes	Yes	No
34	Nashville	34	M	Cadaver	No	No	Yes	Yes	No
35	Louisville	32	M	Brother	Yes	No	Yes	Yes	No
36	Cape Town**	50	M	Cadaver	No	No	Yes	Yes	Yes
37	Stockholm, Sweden	58	M	Cadaver	No	No	Yes	Yes	No
38	Salt Lake City	42	M	Cadaver	No	No	Yes	Yes	Yes
39	Sydney, Australia	48	F	Cadaver	No	No	Yes	Yes	No
40	Toronto***	21	M	Cadaver	No	No	Yes	Yes	Yes
41	Montreal	13	M	Brother	No	No	Yes	Yes	No
42	Toronto	8	F	Cadaver	No	No	Yes	Yes	Yes

Type of tumor	Time after trans-plantation (months)	Organs involved	Outcome	Contributing physician
Squamous cell carcinoma <i>in situ</i>	6	Cervix of uterus	Alive, no recurrence after cryosurgery	Dr. K. Pritzker
Squamous cell carcinoma <i>in situ</i>	35	Cervix of uterus, anterior wall of vagina	Alive, no recurrence after excision	Dr. A. Gordon
Squamous cell carcinoma <i>in situ</i>	36	Cervix of uterus	Cone biopsy, patient being observed at regular intervals	Dr. H. Lee
Squamous cell carcinoma	8	Lower lip	Alive, no recurrence following excision	Dr. D. Leb
Squamous cell carcinoma	25	Lower lip	Alive, no recurrence following excision	Dr. R. Goldman
Squamous cell carcinoma	35	Lower lip	Alive, no recurrence following excision	Dr. R. Goldman
Undifferentiated carcinoma	10	Liver, brain, bone marrow	Dead	Dr. C. Hitchcock
Undifferentiated carcinoma	19	Lung, mediastinal lymph nodes, brain, liver	Dead	Dr. C. Zukoski
Alveolar cell carcinoma of lung	9	Lungs	Dead	Dr. S. Kountz
Dysgerminoma	32	Ovary, peritoneum, mediastinal and axillary lymph nodes	Dead	Dr. W. Kelly
Adenocarcinoma	35	Sigmoid colon, liver	Dead	Dr. F. Derom
Squamous cell carcinoma	62	Metastases in lymph nodes of neck, later widespread metastases. Primary site of tumor unknown	Dead	Dr. C. Zukoski
Embryonal cell carcinoma	2	Testis, abdominal organs, ureter of transplanted kidney, lung	Dead	Dr. D. Leb
Anaplastic small cell adenocarcinoma	17	Stomach, liver, mesentery, peritoneum	Dead	Dr. S. Bosman
Multiple squamous cell carcinomas	38	Scalp	Alive	C. Franksson
Squamous cell carcinoma	32	Lip	Alive	Dr. L. Stevens
Squamous cell carcinoma	29	Right forehead, right nasolabial fold	Alive	Dr. J. H. Stuart
Highly anaplastic transitional cell tumor	6	Kidney, liver, brain, heart, lung	Dead	Dr. G. DeVeber
Hepatocellular carcinoma	32	Liver	Dead	Dr. K. Pritzker
Well differentiated hepatoma	13	Liver	Dead	Dr. A. Millner

* Tumor appeared after immunosuppression was discontinued.

** Heart transplant recipient.

*** Tumor may have been present at the time of transplantation.

With the transplantation of tumor homografts, the task of surveillance in a normal person should by no means be as subtle. Under this circumstance, T antigen(s) in the neoplastic tissue may help to elicit an immune reaction from a recipient but probably only to a very minor degree. The principal response as with any homograft is determined by histocompatibility differences between the donor and recipient. Since the vigor of homologous tumor rejection is thus governed in a general way by the same rules of histocompatibility to which normal tissues are subject (Jensen 1922, Gorer 1937, Snell 1952, Old & Boyse 1964, Sjögren 1965, Burnet 1967, Mogensen & Kissmeyer-Nielsen 1968, Law 1969), the repudiation of a transplanted neoplasm should be preventable by any treatment which is protective for other kinds of homografts.

This major point has been confirmed clinically by a small but revealing series of observations. A few years ago, several different transplantation teams employed renal homografts that had been obtained from cadaveric donors whose deaths were caused by carcinomas of the lung (Martin *et al.* 1965, Wilson *et al.* 1968), pyriform sinus (McIntosh *et al.* 1965), thyroid (Muizniks *et al.* 1968), breast (MacLean *et al.* 1965), or liver (Zukoski *et al.* 1970). In each instance the kidney was not thought to have been involved by tumor at the time of its excision. However, in two instances the homografts were removed within a few days after their transplantation and were found to contain microscopic metastases (MacLean *et al.* 1965, Muizniks *et al.* 1968). These observations were of interest since they showed how easily cancer cells could inadvertently be transferred under these dangerous conditions. The patients did not subsequently develop metastases.

However, the potentially tragic consequences of the practice of accepting cancer victims as donors soon became apparent in the four other patients who had the misfortune to achieve good initial renal function from their grafts and who, therefore, were placed on chronic immunosuppression. Four to 36 months later, malignancies of the same histologic type as that causing the death of the donor were found in the transplanted organs. In two of the four recipients, the tumor had already become autonomous in that it continued to flourish and caused fatal metastases even though immunosuppression was stopped and the renal portion of the composite graft was rejected (Martin *et al.* 1965, McIntosh *et al.* 1965). The local or distant metastases in the other two patients underwent involution and final complete disappearance after discontinuance of immunosuppression and loss of the renal homografts (Wilson *et al.* 1968, Zukoski *et al.* 1970). The spread in Zukoski's remarkable case was very extensive, involving multiple areas in both lungs. Yet at autopsy, several months after stopping azathioprine and prednisone, there was no trace of tumor.

The relative ability of neoplastic tissue to selectively thrive as part of a composite homograft once it has achieved a foothold was also dramatically illustrated by a case of Tunner *et al.* (1971). A kidney containing a hypernephroma was rejected to the point of no function in 12 weeks in spite of immunosuppression. Three weeks later, after an unsuccessful second transplantation, the recipient died. At autopsy, the neoplastic tissue of the transplant was found to be free of histopathologic signs of rejection and to be vigorously invading adjacent structures. In contrast, the non-cancerous part of the kidney had numerous and severe findings of rejection. Conceivably, the 'escape' from control of the neoplastic cells at the same time as rejection of normal tissue from the same donor could be contributed to by the loss of histocompatibility antigens in malignant cells (Weiler 1959, Tyler 1960).

IMMUNOSUPPRESSION AND METASTASES

Some General Principles

Thus far, we have commented upon two kinds of clinical observations in immunosuppressed patients, first concerning *de novo* malignancies and then transplanted ones, that are unequivocal support of the hypothesis of immunologic surveillance. A third situation, and one about which the existing evidence is not so firm, will now be considered as it has also been studied in the organ transplantation environment.

As annotated earlier, acceleration of metastases has been reported in animals treated with prednisone, ALG, and azathioprine. The same thing has been described after the performance of splenectomy (Alford *et al.* 1966). Consequently, there is ample reason to suspect that effective immunosuppression in man might, by the further erosion of an already crumbling surveillance, facilitate the growth or spread of an established neoplasm or of residual tumor after incomplete destruction or extirpation. The thought is worth contemplating even by those in ordinary clinical practice since some of the most widely used cancer chemotherapeutic agents have indisputable immunosuppressive qualities in addition to their tumorocidal ones and might, therefore, theoretically be capable under some circumstances of an effect opposite to that which is desired.

To demonstrate the combination of tumorocidal plus immunosuppressive effects, the four examples of azathioprine, nitrogen mustard, methotrexate, and cyclophosphamide will suffice although numerous others could be cited. Cyclophosphamide is a particularly interesting drug since it has been one of the most extensively evaluated and highly thought of anticancer agents ever released for clinical trial; that it can inhibit the growth of some kinds

of tumors is beyond reasonable doubt. However, it is also an immunosuppressant of such potency that it threatens to replace azathioprine as the cornerstone of therapy in our organ transplantation program (Starzl *et al.* 1971). Because of the latter fact, more attention will have to be paid in the future to the possible adverse effects just alluded to of which drugs like cyclophosphamide are not yet suspect, including the promotion of *de novo* or transplanted tumors as already described or even the fostering of metastases from certain types of primaries as will be discussed below.

Liver Transplantation For Hepatoma

In view of the potentially self-defeating aspects just described of systematic immunosuppression in patients with established cancer, it will come as no surprise that our efforts to treat extensive hepatomas by total hepatectomy and liver replacement have frequently failed due to recurrence of neoplasm in spite of the fact that no tumor was thought to have been left (Starzl 1969, Starzl *et al.* 1970). It might be persuasively argued that the frequency and seriousness of the recurrences were approximately predictable from what is already known (Gustafson 1937, Spatt & Grayzel 1948, Berman 1959)



Figure 5. A small hepatoma (surrounded by arrows) in a liver that was replaced at the age of 3 years, 10 months, because of biliary atresia.

TABLE V
Fate of six patients who received liver replacement for indication of hepatoma and lived long enough after operation to permit observations about course of malignancy

Patient number	Metastases first detected (days postop.)	Location first metastases	Treatment of metastases	Metastases to homograft	Organs ultimately involved	Cause of death and time
OT 8	90	Lungs	Vincristine sulfate; 5 FU; surgical excision of intra-abdominal masses; local X-ray therapy to pelvis	Yes	Brain, lungs, liver, other abdominal organs	Carcinomatosis, 400 days
OT 14	380	Diaphragm, liver, retroperitoneal space	—	Yes	Mediastinum, pleural cavity, diaphragm, retroperitoneal space, liver, pancreas, other abdominal organs	Carcinomatosis; disrupted cholecystoduodenostomy, 432 days*
OT 15	60	Lungs	—	Yes	Lungs, liver, diaphragm	Carcinomatosis, 339 days
OT 23	29	Lungs	—	Yes	Brain, lungs, liver, retroperitoneal space	Carcinomatosis, 143 days
OT 26	59	Lungs	—	No	Lungs	Gastrointestinal hemorrhage, 76 days
OT 33**	—	None found	—	No	None	Alive, 18 months

* Retransplantation had been carried out at 380 days, at which time the first metastases were discovered. By the time of death 52 days later, the extension of the metastases was pronounced.

** The diagnosis was an incidental finding in the liver specimen which had been removed because of biliary atresia.

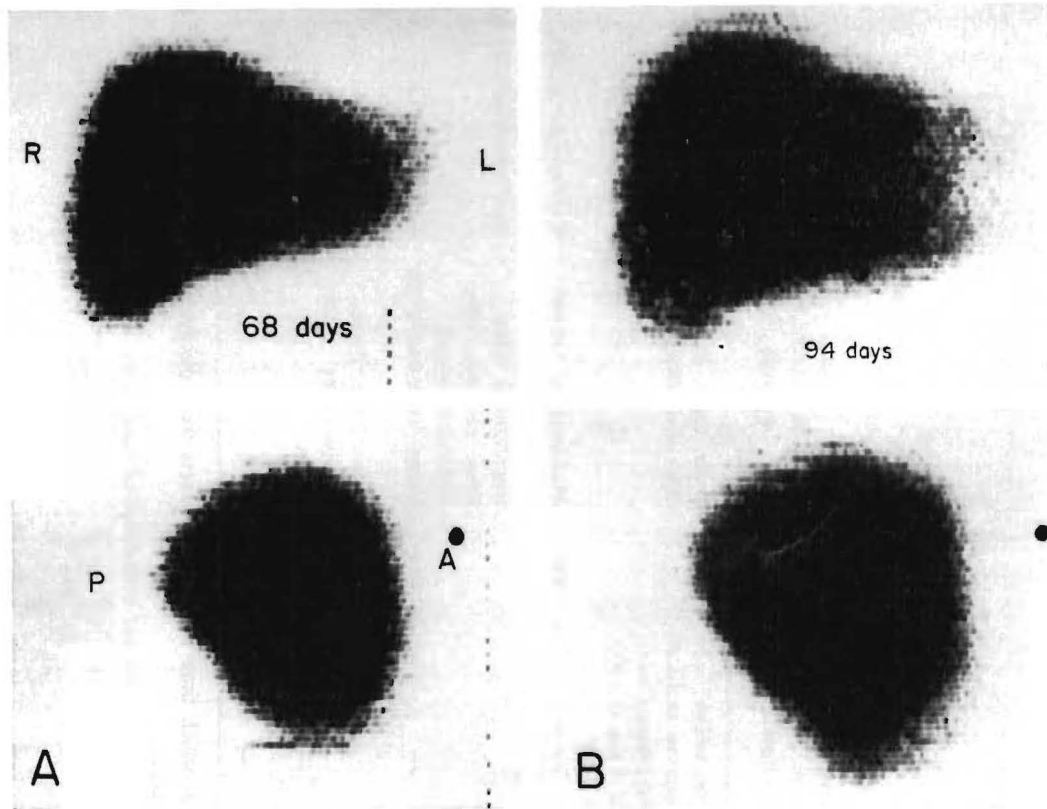

Figure 6. Destruction of an orthotopic liver homograft by tumor recurrence. The posteroanterior and lateral liver scans were obtained with technetium. A: 68 days. The scan is normal. B: 94 days. The patient had become jaundiced. Hepatomegaly is evident. C: 101 days. Multiple areas of poor isotope concentration are now visible. D: 111 days. The process has continued its rapid progression. By the time of death one month later, the homograft was almost completely replaced with carcinoma. (By permission of W. B. Saunders Co., 1969.)

about the highly unfavorable natural history of primary hepatic malignancies. The alternative opinion that growth of residual microscopic deposits was actually enhanced by immunosuppression is equally unprovable. Both views could be consistent with the actual observations, which were as follows.

The preoperative diagnosis of hepatoma was the reason for proceeding with liver transplantation in 12 patients at our institution. Six of these 12 recipients had underlying cirrhosis of the Laennec, postnecrotic, and biliary varieties in 3, 2, and 1 instances, respectively. The biliary cirrhosis was in a 10-year-old child with biliary atresia. An additional unsuspected small



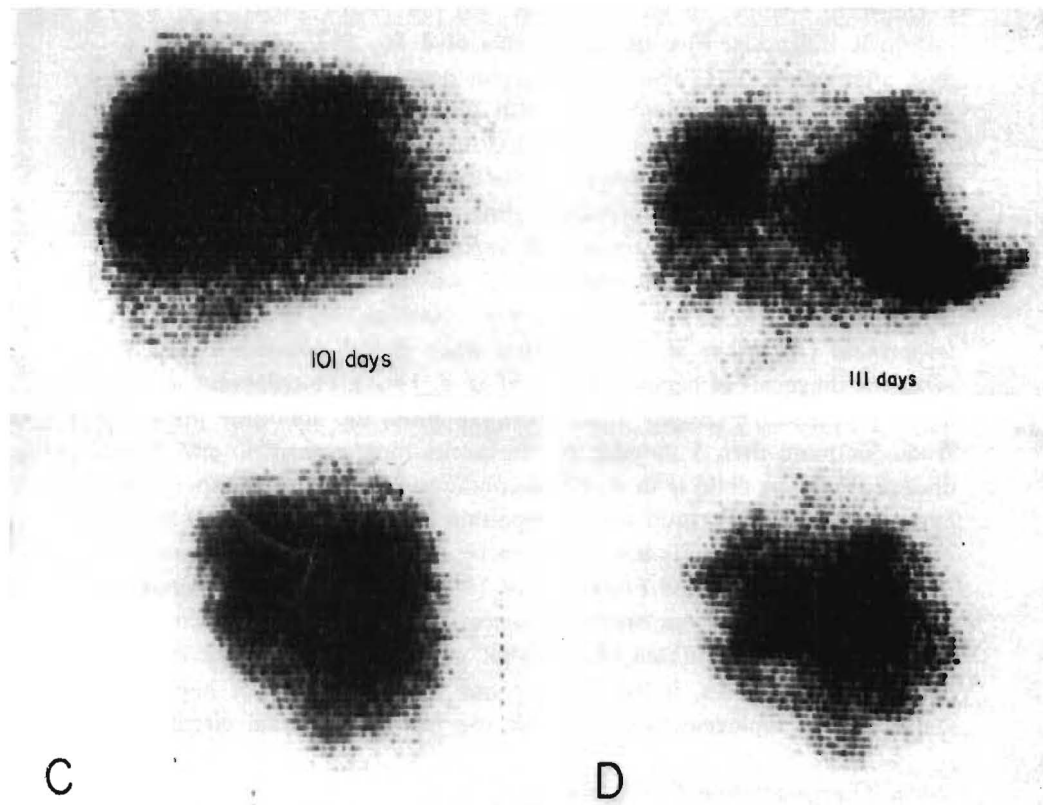

hepatoma (Figure 5) was found in the liver of another child treated for intra-hepatic biliary atresia, making a total of 13 cases available for observation.

Seven of the 12 patients with prospectively diagnosed primary cancer of the liver died early, from $6\frac{1}{2}$ to 39 days after orthotopic hepatic homotransplantation. Five of these cases were amongst the first 7 in our experience; an important contributory cause of failure was the use of livers that had been badly damaged by ischemia. The other 2 patients who were treated at a later time died of technical accidents with subphrenic abscesses and bile peritonitis, respectively. At autopsy, an exhaustive search was made to determine whether any metastases had been missed with the preoperative survey and the operative examination. No residual tumor was found in 6 of the 7 recipients. In the other patient, who died $7\frac{1}{2}$ days after transplantation, there had been previously unsuspected spread to a lumbar vertebra.

The other 6 recipients including the one with an incidental hepatoma lived through the immediate effects of the operation and became available for

longer-term studies. In all 6, hepatic cell carcinoma (hepatoma) was the histologic diagnosis. Five of the patients died 76, 143, 339, 400, and 432 days after operation (Table V). Recurrent neoplasm was responsible for the death of 4 of the recipients. The fifth (OT 26) died of other causes but had developed a metastasis to the left lung. The most common sites of spread (Table V) were the lungs and the liver homografts (4 examples each). In some cases, the rate of secondary growth was amazingly rapid (Figure 6).

The only patient in our series with hepatoma still surviving is the 4-year-old girl with biliary atresia whose tumor was not known in advance to be present (Figure 5). In this case sera were examined for the presence of the fetoprotein (Alpert *et al.* 1971) which when found essentially always signifies the diagnosis of hepatoma (Alpert *et al.* 1968). Fetoglobulin was found in the preoperative sample. After transplantation, the abnormal protein persisted for more than 5 months, but in diminishing quantities until it finally disappeared. The child is in excellent condition 18 months postoperative and apparently has been cured of the hepatoma. A probable cure of hepatoma in one of Calne's patients has also been reported (Evans & Lehmann 1971). However, both Calne and Fortner *et al.* (1970) have also encountered metastases in patients with an otherwise successful liver transplantation.

Because of the high rate of recurrent carcinoma in our own experience and in that of others, it has become our policy in cases of hepatoma to consider liver replacement only under the most exceptional circumstances.

Renal Transplantation For Cancer

As already emphasized, the role, if any, of immunosuppression in promoting the metastases described in the preceding section after liver transplantation could not be proved.

The results of renal transplantation at the same time or at varying times after nephrectomy for Wilm's tumor or renal cell carcinoma have been equally inconclusive. In 9 *bona fide* cases collected from other centers (Penn 1970), mostly from personal communication, there were 5 patients who developed metastases. Two more recipients died too soon after transplantation to provide meaningful follow-up, but the final two lived long enough to be considered cured of their original cancers.

THE ENDOWMENT OF IMMUNOLOGIC SURVEILLANCE

It was not long after the notion of immunologic surveillance became widely known that efforts were made to exploit the concept for the treatment of cancer. The following remarks will be concerned with our own reflections

about the matter (Marchioro *et al.* 1964, Starzl 1964a, Starzl *et al.* 1965) and not with an attempt to review even a fraction of the enormous literature bearing on this possibility. Nevertheless, it is worth mentioning that the idea of endowing a new surveillance apparatus has been a major theme in the clinical work of Dr. George Mathé (1971) and Dr. George Moore (1970) during much of the past decade.

The rationale of all such proposals can best be appreciated by directly quoting Thomas' (1959) view of surveillance as he expressed it in his discussion of a paper by Sir Peter Medawar given at a symposium on hypersensitive states in New York City in 1957. In commenting on the possible biologic significance of homograft rejection, he speculated:

... (Among) functions that leap to the mind ... One has to do with the universal requirement of multicellular organisms to preserve uniformity of cell type and to prevent mutant cells from colonizing and flourishing. This may be a real hazard, if we can judge from the readiness of bacterial cells to undergo mutation, or the weird cell forms of malignant appearance that develop and multiply, and outgrow and replace, normal epithelial cells in tissue cultures. Perhaps, in short, the phenomenon of homograft rejection will turn out to represent a primary mechanism for natural defense against neoplasia. The numerous analogies between this reaction and the immunologically induced destruction of experimental tumors (or their prolonged preservation after flooding an animal with tumor antigen) are consistent with this line of speculation.

If this were indeed the case, one might expect that a defect in the mechanism of delayed-type hypersensitivity would result in special susceptibility to neoplasia ...

It is not difficult to recognize the following thought, written in 1963 (Starzl 1964a), to be a corollary of Thomas' statement:

Immunology may play a significant role in future cancer therapy ... One unexplored approach may be to change the cancer victim's immunologic pattern by replacing it with the reticuloendothelial (lymphoreticular) system of a donor. Since cancer cannot ordinarily be transplanted from one patient to another, there is reason to believe that complete alteration of the immune potential of the patient might cause the tumor to be rejected. Such an approach awaits perfection of techniques of homologous tissue transplantation. In simplified terms, it would be necessary to destroy the patients reticuloendothelial system, and replace it with donated bone marrow or spleen, and perhaps other reticuloendothelial components.

Early Efforts at Promoting a Graft-Versus-Tumor Reaction With Spleen Grafts

In February, April, and May 1963, 4 patients were given whole organ spleen homografts which had been sensitized against the tumor tissue of the eventual recipient by the scheme shown in Figure 7 (Marchioro *et al.* 1964, Starzl *et al.* 1965). In essence, fragments of the carcinoma were removed,

killed by emulsification, mixed with Freund's adjuvant, and injected subcutaneously into the next cancer victim, who 2 to 8 weeks later became the donor of a 'preinstructed' spleen. The splenic transplantations were to the extra peritoneal space of the recipients' iliac fossa, anastomosing the splenic vessels to the hypogastric artery and the external iliac vein.

The types of malignancies were alveolar cell carcinoma of the lung and carcinomas of the stomach (2 cases), and kidney. Postoperative immunosuppression was given with azathioprine and prednisone. One of the recipients developed an acute hemolytic anemia, probably because of a breach of red cell group compatibility (tissue transfer from Group 0 to A). This patient ruptured his new spleen and died 10 days postoperatively of aspiration while on the way to the operating room. The other 3 recipients died of metastases after 2, 3, and 21 months. By the time of autopsy, the splenic homografts had involuted.

The two organs that had been in residence for 2 and 3 months weighed 400 and 240 grams, respectively. They were very firm. Microscopically, broad bands of fibrous connective tissue and/or necrotic areas replaced large amounts of parenchyma (Figure 8). Scattered throughout were small patches

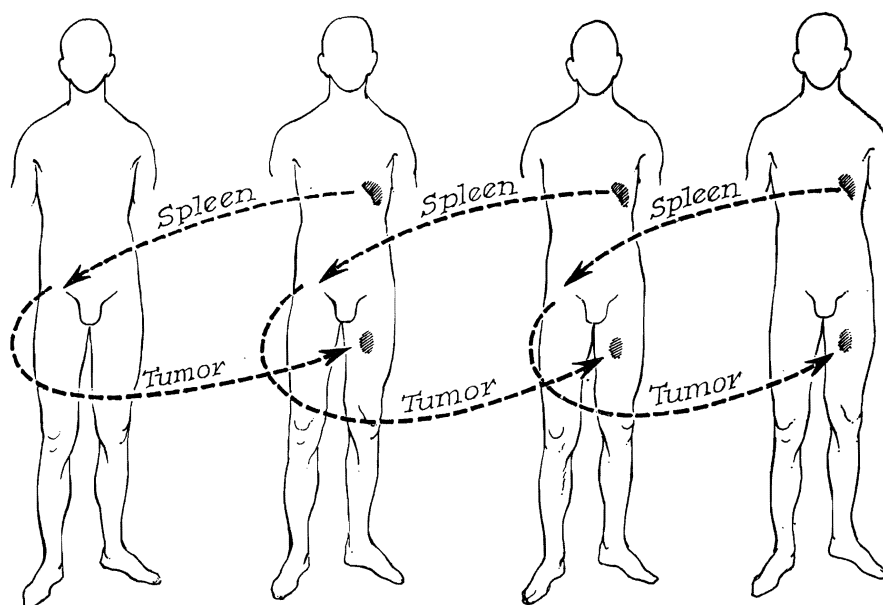

Figure 7. Experimental procedure in patients with disseminated malignancies who were treated with splenic homotransplantation. Note that the donor is sensitized with the recipient's tumor in each case. (By permission of *Sth. med. J.* 58, 131, 1965.)

of hemorrhage and some aggregates of lymphocytes. White pulp was not identified. The patient who lived for 21 months had immunosuppression stopped 9 months post-transplantation. By the time of death from carcinoma, one year later, the residual spleen graft had become a first-sized mass of connective tissue; the splenic artery and vein were thrombosed.

The natural history of the malignancies was not altered in any obvious way. In retrospect, it must be conceded that the trials could not be properly evaluated since rejection of the homografts was not prevented in any of the three longest surviving cases. The two homografts retrieved at autopsy after 2 and 3 months retained gross characteristics of spleen, but microscopic study showed architectural disruptions so extensive that it is difficult to conceive of functional integrity of the organs in terms of a chronic graft-versus-tumor reaction.

The use of whole spleen homotransplantation for the treatment of malignant neoplasm has not been described by any other group. However, Woodruff attempted the intravenous infusion of spleen cell suspensions (Woodruff & Nolan 1963). Apparently the course of the widespread tu-



Figure 8. Photomicrograph of splenic homograft obtained at autopsy 2 months post-operatively. Note the widespread necrosis with complete loss of architecture (hematoxylin and eosin, $\times 80$). (By permission of *Ann. N.Y. Acad. Sci.* **120**, 626, 1964.)

mors in his patients was not substantially affected, inasmuch as there have been no follow-ups to the mildly optimistic preliminary communication.

Bone Marrow and Graft-Versus-Tumor Reactions

The Barrier of the Graft-Versus-Host Reaction. There are two sequential problems that must be solved before the transplantation of immunocompetent tissue can be evaluated for the treatment of human malignancy. The first, and one toward which major progress has been made, is to prevent *rejection of the graft* by the host. The second is to prevent fatal *rejection of the host* by the graft while at the same time retaining enough graft-versus-host activity to permit killing of the neoplasm.

Speculation about a differential lethal effect upon a tumor in combination with a sparing of normal recipient tissues and organs may require the special kind of optimism that strays beyond logic. However, the potential role of T-antigens in promoting such a specific vulnerability of neoplastic cells was discussed earlier. In addition, the possibility cannot be excluded that neoplastic tissue might present a spectacularly susceptible target to a graft-versus-host reaction for strictly non-immunologic reasons. The relative ease with which tumor tissue can be damaged is the essential reason for the success of many other kinds of anticancer treatment including irradiation.

For the moment, the question of a differential graft-versus-host reaction must remain moot since the simple fact is that the satisfactory test conditions to provide an answer have not yet been fulfilled. A few successful bone marrow transplantations have been performed, but essentially always between siblings with identity of the major histocompatibility (HL-A) system (Bach *et al.* 1968, Gatti *et al.* 1968, Mathé *et al.* 1970, Santos *et al.* 1970, Speck *et al.* 1970), and even then usually for the indication of one of the immune deficiency diseases. In the event of a compatibility so perfect that no adverse consequences are seen, much of the therapeutic potential offered by a vigorous graft-versus-host reaction would be predicted to be lost. Yet, with all other kinds of donors, including those from within the family, the outcome has been a fatal graft-versus-host reaction.

It is probable that the exceedingly limited reference in which bone marrow transplantation has had any chance at all of success is partly due to the kind of immunosuppression that has been employed. In the first trials for patients not suffering from spontaneous immunologic deficiency, total body irradiation was used (Van Bekkum & DeVries 1967, Mathé *et al.* 1971). More recently, cyclophosphamide, other drugs, or antilymphocyte globulin (ALG) have been employed. With all these agents, the principle has been to cripple the recipient immunologically in advance of grafting. For example, cyclophosphamide which is presently enjoying a wave of popularity

has been given for a few days before the marrow infusion in the prodigious daily quantities of 45–200 mg/kg (Bortin *et al.* 1971, Santos 1971). After transplantation, little or no therapy has been provided. What has been asked in such cases is the almost instant induction of tolerance in the recipient in order to make possible graft acceptance but with the added proviso that there be good enough histocompatibility to avoid the fatal graft-versus-host reaction that would otherwise ensue without follow-up treatment.

To achieve more than isolated successes after bone marrow transplantation even with the highly favorable double haplotype identical sibling combinations, it would seem reasonable to give less extreme but more protracted treatment such as that used after whole organ transplantation. When this is done after transplantation of kidneys, livers, and hearts, a characteristic cycle transpires during which the host-graft relationship is altered and after which the degree of immunosuppression required to retain the graft is reduced in successful cases (Starzl 1964b, 1969). This kind of immunosuppressive regimen, which would simultaneously treat the immunocompetent cells of the host as well as those of the graft with combinations of agents, has not been evaluated for bone marrow transplantation.

A Justification for Hope. Earlier, a possible element of circular reasoning was mentioned in any scheme to exploit controlled graft-versus-host reactions to treat human tumors. The circle begins with the firm evidence that immunosuppression emasculates surveillance and, therefore, is a factor in oncogenesis. It could close with the acknowledgment that effective and probably chronic immunosuppression must be used to prevent and/or combat complicating and lethal graft-versus-host reactions that must be dealt with if bone marrow is to be given to patients in the hope of suppressing neoplasia. It is possible that the appropriate juggling of all the biological and therapeutic factors to achieve the desired effect upon neoplastic growth will prove to be an impracticality.

If so, an important prospect for therapy will be lost since there is considerable evidence, recently summarized by Santos (1971), that bone marrow grafts can have a profoundly inhibitory effect upon malignancies. In more than a dozen cases, patients have had remissions of leukemia lasting from several weeks to as long as 8 months after bone marrow transplantation. Moreover, other kinds of malignancy have been noted to regress or disappear for shorter intervals in animals which died from graft-versus-host reaction, infection, or other causes. As an example in dogs, Epstein *et al.* (1971) of Seattle recently reported tumor involution in a series of sarcomas and one anaplastic carcinoma. Eight of their animals lived for more than a week after successful bone marrow transplantation with maximum survival of 60 days. None of these dogs had any residual tumor at the time of its death.

SUMMARY

The hypothesis that immunologic surveillance is nature's way of preventing and controlling malignant neoplasia has received three kinds of support from clinical observations after organ transplantation under continuous immunosuppression. First, *de novo* epithelial or mesenchymal tumors have been observed throughout the world in 57 chronic survivors of whole organ transplantation, including 15 of our own patients, for an incidence far exceeding that in a normal population. Second, malignant tumors have been accidentally transplanted along with renal homografts, have become autonomous and invasive once well established, but have been rejected in two instances after stopping immunosuppression. Finally and least conclusively, the environment for metastatic growth of residual tumor may have been made more permissive after total hepatectomy or nephrectomy followed by liver or kidney transplantation.

If the surveillance hypothesis is accepted and if it is conceded that clinically evident cancer represents a failure of a fundamental biologic control system, it becomes natural to consider means of conferring *new* immunologic defenses upon patients with uncontrolled malignancy. This has been attempted by us with whole organ spleen transplantation and by others with transplantation of bone marrow or other immunocompetent tissue. Long-term cures have not been obtained, but there have been some indications of an antitumor effect of such grafts. Further testing of this approach will require better regulation of the consequences of graft-versus-host reactions, possibly by applying some principles of immunosuppression that have been well standardized with the transplantation of whole organs.

REFERENCES

- Agosin, M., Christen, R., Badinez, O., Gasic, G., Neghme, A., Pizarro, O. & Jarpa, A. (1952) Cortisone induced metastases of adenocarcinoma in mice. *Proc. Soc. Exp. Biol. Med.* **80**, 128.
- Albert, D. & Ziedman, I. (1962) Relation of glucocorticoid activity of steroids to number of metastases. *Cancer Res.* **22**, 1297.
- Alford, T. C., Stoneburner, L. L. & Holinshead, A. C. (1966) Effect of spleen and lymph node removal on adenovirus tumor growth. *Arch. Surg.* **93**, 971.
- Allison, A. C., Berman, L. D. & Levey, R. H. (1967) Increased tumor induction by adenovirus type 12 in thymectomized mice and mice treated with antilymphocyte serum. *Nature (Lond.)* **215**, 185.
- Alpert, E., Starzl, T. E., Schur, P. H. & Isselbacher, K. J. (1971) Serum alpha-fetoprotein in hepatoma patients after liver transplantation. *Gastroenterology*. In press.
- Alpert, M. E., Uriel, J. & de Nechaud, B. (1968) Alpha-fetoglobulin in the diagnosis of human hepatoma. *New Engl. J. Med.* **278**, 984.

- Anigsten, L., Anigsten, D. M., Rennels, E. G. & O'Steen, W. K. (1966) Induced alteration of resistance to transplantable mammary adenocarcinoma in mice neonatally inoculated with rat thymus antiserum. *Cancer Res.* **26**, 1867.
- Bach, F. H., Albertini, R. J., Anderson, J. L., Joo, P. & Bortin, M. (1968) Bone-marrow transplantation in a patient with Wiskott-Aldrich syndrome. *Lancet* **2**, 136.
- Baserga, R. & Shubik, P. (1954) Action of cortisone on disseminated tumor cells after removal of the primary growth. *Science* **121**, 100.
- Berman, C. (1959) Primary carcinoma of the liver. *Bull. N.Y. Acad. Sci.* **35**, 275.
- Bortin, M. M., Saltzstein, E. C., Waisbren, B. A., Kay, S. A., Hong, R. & Bach, F. (1971) Bone-marrow transplantation for aplastic anemia. Establishment of chimerism using multiple HL-A identical donors following pretreatment with cyclophosphamide. *Transplantation* **11**, 573.
- Bremberg, S., Klein, E. & Stjernsward, J. (1967) Effects of heterologous antilymphoid-cell serum on tumor isografts and viral leukemogenesis. *Cancer Res.* **27**, 2113.
- Burnet, F. M. (1957) Cancer: A biological approach. *Brit. med. J.* **1**, 779 and 841.
- Burnet, F. M. (1963) The evolution of bodily defence. *Med. J. Austr.* **2**, 817.
- Burnet, F. M. (1967) Immunologic aspects of malignant disease. *Lancet* **1**, 1171.
- Burnet, F. M. (1969) The evolution of adaptive immunity in vertebrates. *Acta path. microbiol. scand.* **76**, 1.
- Burnet, F. M. (1970) The concept of immunological surveillance. *Progr. exp. Tumor Res.* **13**, 1.
- Casey, T. P. (1968) Azathioprine (Imuran) administration and the development of lymphomas in N.Z.B. mice. *Clin. exp. Immunol.* **3**, 305.
- Davis, R. C. & Lewis, J., Jr. (1967) Effect of thymectomy on an antilymphocyte serum treated human tumor xenograft. *Surg. Forum* **18**, 229.
- Dent, P. B., Peterson, R. D. A. & Good, R. A. (1968) The relationship between immunologic function and oncogenesis. In: *Immunologic Deficiency Diseases in Man*, ed. Good, R. A. & Bergsma, D., p. 443. (Birth Defects Original Article Series, Vol.4). National Foundation Press.
- Deodhar, S. D., Crik, G., Jr. & Schofield, P. F. (1968) Immunosuppression in allogeneic murine tumor system: A model for the study of antilymphocyte serum. *Lancet* **1**, 168.
- Deodhar, S. D., Kuklinea, A. G., Vidt, D. G., Robertson, A. L. & Hazard, J. B. (1969) Development of reticulum cell sarcoma at the site of antilymphocyte globulin injection in a patient with renal transplant. *New Engl. J. Med.* **280**, 1104.
- Doak, P. B., Montgomerie, J. Z., North, J. D. K. & Smith, F. (1968) Reticulum cell sarcoma after renal homotransplantation and azathioprine and prednisone therapy. *Brit. med. J.* **2**, 746.
- Doll, R., Payne, P. & Waterhouse, J. (eds.) (1966) *Cancer Incidence in Five Continents. A Technical Report*. (International Union against Cancer). Springer, New York.
- Epstein, R. B., Graham, T. C., Storb, R. & Thomas, E. D. (1971) Studies of marrow transplantation, chemotherapy and cross circulation in canine lymphosarcoma. *Blood* **37**, 349.
- Evans, D. B. & Lehmann, H. (1971) Pseudocholinesterase activity in liver transplantation. *Lancet* **1**, 1040.
- Fisher, E. R., Soliman, O. & Fisher, B. (1969) Effect of antilymphocyte serum on parameters of growth of MCA-induced tumours. *Nature (Lond.)* **221**, 287.
- Foley, E. J. (1933) Antigenic properties of methyl cholanthrene induced tumors in mice of the strain of origin. *Cancer Res.* **13**, 835.

- Foley, E. J. & Silverstein, R. (1951) Progressive growth of C₃H mouse lymphosarcoma in CF₁ mice treated with cortisone acetate. *Proc. Soc. Exp. Biol. (N.Y.)* **77**, 713.
- Fortner, J. G., Beattie, E. J., Jr., Shiu, M. H., Kowano, N. & Howland, W. S. (1970) Orthotopic and heterotopic liver homografts in man. *Ann. Surg.* **172**, 23.
- Gatti, R. A., Menwissen, H. J., Allen, H. D., Hong, R. & Good, R. A. (1968) Immunological reconstitution of sex-linked lymphopenic immunological deficiencies. *Lancet* **2**, 1366.
- Gorer, P. A. (1937) The genetic and antigenic basis of tumor transplantation. *J. Pathol. Bact.* **44**, 691.
- Grant, G. A. & Miller, J. F. A. P. (1965) Effect of neonatal thymectomy in the induction of sarcomata in C57BL mice. *Nature (Lond.)* **205**, 1124.
- Green, I., Litwin, S., Adlersberg, R. & Rubin, I. (1966) Hypogammaglobulinemia with late development of lymphosarcoma. *Arch. intern. Med.* **118**, 592.
- Gustafson, E. G. (1937) An analysis of 62 cases of primary carcinoma of the liver based on 24,400 necropsies at Bellevue Hospital. *Ann. intern. Med.* **11**, 889.
- Hellman, K., Hawkins, R. I. & Whitecross, S. (1968) Antilymphocytic serum and tumour dissemination. *Brit. med. J.* **2**, 533.
- Hirsch, M. S. & Murphy, F. A. (1968) Effects of antithymocyte serum on Rauscher virus infection of mice. *Nature (Lond.)* **218**, 478.
- Huber, J. (1968) Experience with various immunologic deficiencies in Holland. In: *Immunologic Deficiency Diseases in Man*, ed. Bergsma, D. & Good, R. A., p. 53. (Birth Defects Original Article Series, Vol. 4). National Foundation Press.
- Immunology and Cancer (1968) *Lancet* **1**, 1298.
- Isojima, S., Yagi, Y. & Pressman, D. (1969) Antigens common to rat hepatomas induced with 2-acetylaminofluorene. *Cancer Res.* **29**, 140.
- Jensen, C. O. (1922) Experimentelle Untersuchungen über Krebs bei Mäusen. *Zbl. Bakt.* **34**, 28.
- Kay, S., Frable, W. J. & Hume, D. M. (1970) Cervical dysplasia and cancer developing in woman on immunosuppression therapy for renal homotransplantation. *Cancer* **26**, 1048.
- Klein, G. (1966) Tumor antigens. *Ann. Rev. Microbiol.* **20**, 223.
- Law, L. W. (1969) Studies of the significance of tumor antigens in induction and repression of neoplastic disease. Presidential address. *Cancer Res.* **29**, 1.
- MacLean, L. D., Dossetor, J. B., Gault, M. H., Oliver, J. A., Inglis, F. G. & MacKinnon, K. J. (1965) Renal transplantation using cadaver donors. *Arch. Surg.* **91**, 288.
- McIntosh, D. A., McPhaul, J. J., Jr., Peterson, E. W., Harvin, J. S., Smith, J. R., Cook, F. E., Jr. & Humphreys, J. W., Jr. (1965) Homotransplantation of a cadaver neoplasm and a renal homograft. Letter to the editor. *J. Amer. med. Ass.* **192**, 1171.
- McKhann, C. F. (1969) Primary malignancy in patients undergoing immunosuppression for renal transplantation. A request for information. *Transplantation* **8**, 209.
- Mandel, M. A. & Decosse, J. J. (1969) Effect of antithymocyte sera on the growth of plasma cell tumors in mice. *Surg. Forum* **20**, 109.
- Marchioro, T. L., Fudenberg, H., Rowlands, D., Rifkind, D., Waddell, W. R. & Starzl, T. E. (1964) Splenic homotransplantation. *Ann. N.Y. Acad. Sci.* **120**, 626.
- Martin, D. C., Rubini, M. & Rosen, V. J. (1965) Cadaveric renal homotransplantation with inadvertent transplantation of carcinoma. *J. Amer. med. Ass.* **192**, 82.
- Martinez, C., Dalmaso, A. P. & Good, R. A. (1962) Acceptance of tumor homografts by thymectomized mice. *Nature (Lond.)* **194**, 1289.

- Mathé, G., Amiel, J. L. & Schwarzenberg, L. (1971) *Bone Marrow Transplantation and Leukocyte Transfusion*. Charles C. Thomas, Springfield, Ill.
- Mathé, G., Amiel, J. L., Schwarzenberg, L., Choay, J., Trolard, P., Schneider, M., Hayat, M., Schlumberger, J. R. & Jasmin, C. (1970) Bone marrow graft in man after conditioning by antilymphocytic serum. *Transplant. Proc.* **3**, 325.
- Miller, J. F. A. P., Ting, R. C. & Law, L. W. (1964) Influence of thymectomy on tumor induction by polyoma virus in C57BL mice. *Proc. Soc. Exp. Biol. Med.* **116**, 323.
- Mogensen, B. & Kissmeyer-Nielsen, F. (1968) Histocompatibility antigens on the HL-A locus in generalized gestational choriocarcinoma. *Lancet* **1**, 721.
- Moore, G. E. (1970) Tumors. *Surg. Gynec. Obstet.* **130**, 322.
- Muizniks, H. W., Berg, J. W., Lawrence, W., Jr. & Randall, H. T. (1968) Suitability of donor kidneys from patients with cancer. *Surgery* **64**, 871.
- Old, L. J. & Boyse, E. A. (1964) Immunology of experimental tumors. *Ann. Rev. Med.* **15**, 167.
- Page, A. R., Hansen, A. E. & Good, R. A. (1963) Occurrences of leukemia and lymphoma in patients with agammaglobulinemia. *Blood* **21**, 197.
- Penn, I. (1970) *Malignant Tumors in Organ Transplant Recipients*. Springer-Verlag, New York.
- Penn, I., Halgrimson, C. G. & Starzl, T. E. (1971) *De novo* malignant tumors in organ transplant recipients. *Transplant. Proc.* **3**, 773.
- Penn, I., Hammond, W., Brettschneider, L. & Starzl, T. E. (1969) Malignant lymphomas in transplantation patients. *Transplant. Proc.* **1**, 106.
- Penn, I. & Starzl, T. E. (1970) Malignant lymphomas in transplantation patients. A review of the world experience. *Int. J. clin. Pharmacol. Ther. Toxicol.* **3**, 49.
- Prehn, R. T. & Main, J. M. (1957) Immunity to methylcholanthrene induced sarcomas. *J. nat. Cancer Inst.* **18**, 769.
- Pritzker, K. P. H., Huang, S. N. & Marshall, K. G. (1970) Malignant tumors following immunosuppressive therapy. *Canad. med. Ass. J.* **103**, 1362.
- Rabbat, A. G. & Jeejeebhoy, H. F. (1970) Heterologous antilymphocyte serum (ALS) hastens the appearance of methylcholanthrene induced tumours in mice. *Transplantation* **9**, 164.
- Santos, G. W. (1971) Application of marrow grafts in human disease: Its problems and potential. In: *Current Problems in Immunobiology*, ed. Hanna, M. G., Jr. Plenum Publ. Co. In press.
- Santos, G. W., Sensenbrenner, L. L., Burke, P. J., Colvin, O. M., Owens, A. H., Jr., Bins, W. B. & Slavin, R. E. (1970) Marrow transplantation in man following cyclophosphamide. *Transplant. Proc.* **3**, 400.
- Schneck, S. A. & Penn, I. (1971) *De novo* cerebral neoplasms in renal transplant recipients. *Lancet* **1**, 983.
- Schwartz, R., Schwartz, J. A., Armstrong, M. Y. K. & Beldotti, L. (1966) Neoplastic sequelae of allogenic disease. I. Theoretical considerations and experimental design. *Ann. N.Y. Acad. Sci.* **129**, 804.
- Siegel, J. H., Janis, R., Alper, J. C., Schutte, H., Robbins, L. & Blaufox, M. D. (1969) Disseminated visceral Kaposi's sarcoma appearing after human renal allografting. *J. Amer. med. Ass.* **207**, 1493.
- Simmons, R. L., Kelly, W. D., Tallent, M. B. & Najarian, J. S. (1970) Cure of dysgerminoma with widespread metastases appearing after renal transplantation. *New Engl. J. Med.* **283**, 190.

- Sjögren, H. O. (1965) Transplantation methods as a tool for detection of tumor specific antigens. *Progr. exp. Tumor Res.* **6**, 289.
- Snell, G. D. (1952) The immunogenetics of tumor transplantation. *Cancer Res.* **12**, 543.
- Southam, C. M. (1964) Host defense mechanisms and human cancer. *Ann. Inst. Pasteur (Paris)* **107**, 585.
- Spatz, S. D. & Grayzel, D. M. (1948) Primary carcinoma of the liver. *Amer. J. Med.* **5**, 570.
- Speck, B., Dooren, L. J., DeKoning, J., van Bekkum, D. W., Eernisse, J. G., Elkerbout, F., Vossen, J. M. & van Rood, J. J. (1970) Clinical experience with bone marrow transplantation: Failure and success. *Transplant. Proc.* **3**, 409.
- Starzl, T. E. (1964a) Frontiers of surgery. In: *Christopher's Textbook of Surgery*, ed. Davis, L., p. 1429. W. B. Saunders Co., Philadelphia.
- Starzl, T. E. (1964b) *Experience in Renal Transplantation*. W. B. Saunders Co., Philadelphia.
- Starzl, T. E. (1968) Discussion of Murray, J. E., Wilson, R. E., Tilney, N. L., Merrill, J. P., Cooper, W. C., Birtch, A. G., Carpenter, C. B., Hager, E. B., Dammin, G. J. & Harrison, J. H.: Five years experience in renal transplantation with immunosuppressive drugs: Survival, function, complications, and the role of lymphocyte depletion by thoracic duct fistula. (Presented at the American Surgical Assoc., Boston, Mass., April 17, 1968). *Ann. Surg.* **168**, 416.
- Starzl, T. E. (with the assistance of C. W. Putnam) (1969) *Experience in Hepatic Transplantation*. W. B. Saunders Co., Philadelphia.
- Starzl, T. E., Giles, G., Lilly, J., Takagi, H., Martineau, G., Schroter, G., Halgrimson, C. G., Penn, I. & Putnam, C. W. (1970) Indications for orthotopic liver transplantation; with particular reference to hepatoma, biliary atresia, cirrhosis, Wilson's disease and serum hepatitis. *Transplant. Proc.* **3**, 308.
- Starzl, T. E., Groth, C. G., Brettschneider, L., Smith, G. V., Penn, I. & Kashiwagi, N. (1969) Perspectives in organ transplantation. (Presented at the Swiss Society of Immunology, Davos, Switzerland, March 27, 1968). *Antibiot. Chemother. (Basel)* **15**, 349.
- Starzl, T. E., Halgrimson, C. G., Penn, I., Martineau, G., Schroter, G., Amemiya, H., Putnam, C. W. & Groth, C. G. (1971) Cyclophosphamide and human organ transplantation. *Lancet* **2**, 70.
- Starzl, T. E., Marchioro, T. L., Rifkind, D., Rowlands, D. T., Jr. & Waddell, W. R. (1965) Clinical experience with organ transplantation. *Sth. med. J. (Bgham, Ala.)* **58**, 131.
- Starzl, T. E., Porter, K. A., Halgrimson, C. G., Andres, G., Hurwitz, R., Giles, G., Terasaki, P. I., Penn, I., Lilly, J., Starkie, S. J., Schroter, G. P. J. & Putnam, C. W. (1970b) Long term survival after renal transplantation in humans. With special reference to histocompatibility matching, thymectomy, homograft glomerulonephritis, heterologous ALG, and recipient malignancy. *Ann. Surg.* **172**, 437.
- Starzl, T. E., Porter, K. A., Iwasaki, Y., Marchioro, T. L. & Kashiwagi, N. (1967) The use of antilymphocyte globulin in human renal homotransplantation. In: *Antilymphocytic Serum*, ed. Wolstenholme, G. E. W. & O'Connor, M., pp. 4-34. J. and A. Churchill Ltd., London.
- Starzl, T. E., Putnam, C. W., Brettschneider, L. & Penn, I. (1970c) The prospect of organ transplantation in cancer surgery. (Presented at the Sixth National Cancer Conference, Denver, Colorado, September 18, 1968). *Proceedings of the Sixth National Cancer Conference*, pp. 45-55. J. P. Lippincott Co., New York.

- Tallent, M. B., Simmons, R. L. & Najarian, J. S. (1971) Primary carcinoma of the cervix appearing in immunosuppressed renal transplant recipient. *Amer. J. Obstet. Gynec.* **109**, 663.
- Thomas, L. (1959) Discussion of paper by P. B. Medawar (1957) Reactions to homologous tissue antigens in relation to hypersensitivity, March 12 and 13, 1957, New York City. (Symposium No. 9, New York Academy of Science). *Cellular and Humoral Aspects of the Hypersensitive States*, ed. Lawrence, H. S., p. 530. Paul Hoeber, Inc., New York.
- Toolan, H. W. (1953) Growth of human tumors in cortisone-treated laboratory animals, the possibility of obtaining permanently transplantable human tumors. *Cancer Res.* **13**, 389.
- Tunner, W. S., Goldsmith, E. I. & Whitsell, J. C., II (1971) Human homotransplantation of normal and neoplastic tissue from the same organ. *J. Urol.* **105**, 18.
- Tyler, A. (1960) An immunological analysis of cancer. *J. nat. Cancer Inst.* **25**, 1197.
- Van Bekkum, D. W. & DeVries, M. J. (1967) *Radiation Chimeras*. Academic Press, New York.
- Vandeputte, M., Denys, P., Leyten, R. & Desomer, P. (1963) The oncogenic activity of polyoma virus in thymectomized rats. *Life Sci.* **2**, 475.
- Vredevoe, D. L. & Hays, E. F. (1969) Effect of antilymphocytic and antithymocytic sera on the development of mouse lymphoma. *Cancer Res.* **29**, 1685.
- Walker, D., Gill, T. J., III, & Corson, J. M. (1971) Leiomyosarcoma in a renal allograft recipient treated with immunosuppressive drugs. *J. Amer. med. Ass.* **215**, 2084.
- Weiler, E. (1959) Loss of specific cell antigen in relation to carcinogenesis. In: *Ciba Foundation Symposium on Carcinogenesis*, p. 165. Churchill, London.
- Wilson, R. E., Hager, E. B., Hampers, C. L., Carson, J. M., Merrill, J. P. & Murray, J. E. (1968) Immunologic rejection of human cancer transplanted with a renal allograft. *New Engl. J. Med.* **278**, 479.
- Woodruff, M. F. A. & Nolan, B. (1963) Preliminary observations on treatment of advanced cancer by injection of allogeneic spleen cells. *Lancet* **2**, 426.
- Zukoski, C. F., Killen, D. A., Ginn, E., Matter, B., Lucas, D. O. & Seigler, H. F. (1970) Transplanted carcinoma in an immunosuppressed patient. *Transplantation* **9**, 71.
- Zukoski, C. F., Simmons, J. L., Killen, D. A., Ginn, E., Matter, B., Lucas, D., Seigler, H. & Crews, D. (1968) Cancer in patients on immunosuppressive therapy. Transplanted and spontaneous. *J. Amer. med. Ass.* **204**, 537.